

**Open Access** 

# Case Report

# Tertiary Lyme Disease

#### Herbert B. Allen<sup>\*</sup>, Rina M. Allawh, Katherine Gresham, Kevin Donnelly and Kavita Goyal

Department of Dermatology, Drexel University College of Medicine, USA

\*Corresponding author: Herbert B. Allen, MD, Department of Dermatology, Drexel University College of Medicine, 219 N. Broad St., 4th floor Philadelphia, PA 19107, USA, Tel: 215-752 5550; Fax: 215-762 5570; E-mail: hba25@drexel.edu

Received date: March 19, 2018; Accepted date: March 20, 2018; Published date: March 28, 2018

**Copyright:** © 2018 Allen HB, et al. This is an open-access article distributed under the terms of the Creative Commons Attribution License, which permits unrestricted use, distribution, and reproduction in any medium, provided the original author and source are credited.

#### Abstract

Tertiary syphilis is a well-defined spirochete disease occurring many years after the primary infection. It occurs in approximately 30% of untreated syphilis patients and is mostly seen in the cardiovascular system, the brain and the skin. Other organs such as liver of joints show much less frequent involvement. In this discussion, we consider monoarticular arthritis and Alzheimer's disease as tertiary Lyme disease, another spirochete malady. Our patient with so called "Montauk knee" had a positive Lyme serology and negative clinical and laboratory findings of other arthritis's. Treatment with amoxicillin and rifampin led to a cure of her arthritis. We postulate that our patient with dementia had tertiary Lyme disease because Lyme spirochetes have been cultured from Alzheimer's disease brains and because PCR findings have also confirmed the presence of *Borrelia burgdorferi*. We have shown how the spirochetes are likely responsible for the biofilms in the organs involved; such biofilms are integral to the pathology noted in the disorders in question. We discuss how biofilm dispersers together with bactericidal antibiotics are or are not effective in treatment.

Keywords: Alzheimer's disease; Lyme serology; arthritis; Amoxicillin

### Introduction

Lyme disease is a spirochete disease transmitted from the bite of a blacklegged tick infected with *Borrelia burgdorferi*. In this regard, it differs from syphilis, the classic spirochete disease, which is usually transmitted sexually. Syphilis can be divided into stages (primary, secondary, latent, tertiary) relatively easily whereas Lyme disease, after its primary stage cannot be as easily categorized. We report herein on two patients with tertiary Lyme disease: one actual with Lyme arthritis and one recreated posthumously from pathology and available information. The only information that was not de-identified in the second patient was age and sex.

## **Case Reports**

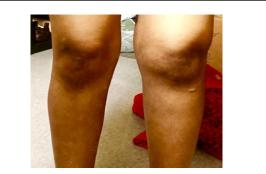

**Figure 1:** Lyme Arthritis, "Montauk" knee; treated for 1 month with 200 mg Doxycycline daily; no resolution.

Patient one, an undergraduate 21-year-old woman of East Asian descent developed arthritis in her left knee. This was characterized by

marked swelling (Figure 1) limited range of motion, and pain worsened by motion.

She had no known history of a tick bite or a rash, especially no erythema migrans rash. At the time her arthritis developed, she had a positive Lyme serology and negative ANA, RPR, and rheumatoid arthritis factors. Her routine complete metabolic panel including uric acid was also within normal limits. Therapy, for presumptive Lyme arthritis, with doxycycline 200 mg daily was initiated, and she had been taking this faithfully for one month. The swelling and pain were still present after that course of treatment.

This protocol with doxycycline was considered a treatment failure and was discontinued. She was begun on amoxicillin 500 mg three times daily and rifampin 300 mg daily. After one month of treatment, the swelling and pain were gone (Figure 2) and she wanted to know "when she could begin running again?"

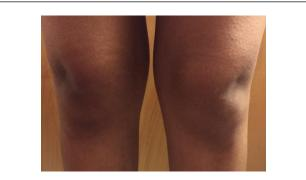

Figure 2: Lyme arthritis resolved; treated with Amoxicillin 1500 mg daily and rifampin 300 mg qd.

Patient two was an 83-year-old man with severe dementia. It is unknown whether he had been a smoker, or if he had diabetes, or if he consumed diet soft drinks as favoured beverages. His hippocampus was shrunken on gross pathology and showed many senile plaques and tangles on routine microscopic pathology (Figure 3).

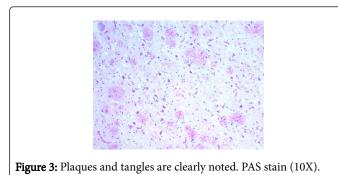

The plaques were formed of biofilms as evidenced by positive staining with PAS and Congo red: these stained the extracellular polysaccharides and amyloid that make up the biofilm (Figures 3 and 4).

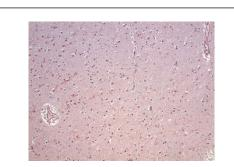

**Figure 4:** Similar staining to PAS; Congo red stains the amyloid that forms the infrastructure of the biofilm (Congo red 10X).

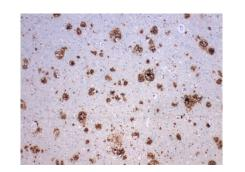

Figure 5: A $\beta$  deposits noted throughout the tissue. A $\beta$  immunostain (10X).

Beta amyloid  $(A\beta)$  was prominent throughout the tissue (Figure 5). A $\beta$  co-localized with the biofilm (Figure 6). The innate system molecule Toll-like receptor 2 (TLR2) was up regulated throughout the tissue (Figure 7). Biofilms were also present inside the neuronal cells (Figure 8) and A $\beta$  was also noted intracellularly (Figure 4).

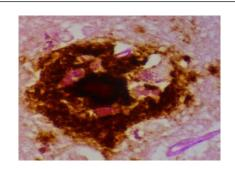

**Figure 6:** Biofilm (pink) and A $\beta$  co-localize and A $\beta$  noted intracellularly (arrows). A $\beta$  immunostain and PAS (40X).

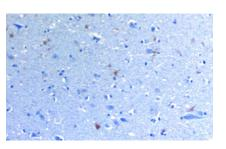

**Figure 7:** Brown-black deposits are TLR2. Toll-like receptor 2 immunostain (10X).

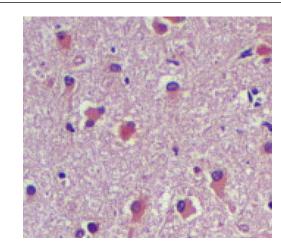

Figure 8: Biofilms noted inside neurons (Congo red 40X).

# Discussion

Patient one presumptively had Lyme arthritis because she had a positive Lyme serology and negative syphilis, lupus erythematous, and rheumatoid arthritis serology. Also negative was her uric acid. There were no skin or nail changes of psoriasis. Doxycycline was ineffective, and the regimen of amoxicillin and rifampin cleared the disease.

Ehrlich has shown that nearly all arthritis requiring joint replacement was associated with microbial biofilms [1]. Consequently,

in a patient with arthritis and a known positive serology, it is not unreasonable to postulate that this was Lyme arthritis and was associated with biofilms made by *Borrelia burgdorferi* [2]. Such biofilms would be impenetrable by doxycycline as well as most other antibiotics [3].

Amoxicillin, a known bactericidal antibiotic, along with rifampin, a known biofilm dispersing agent, resulted in effective treatment for our patient. The rifampin "poked holes" in the biofilm allowing the amoxicillin to penetrate and kill the organisms inside [4]. This is similar to the positive effect noted with ameliorating arthritis in a case series of osteoarthritis treated with amoxicillin and citalopram (another biofilm disperser) [5]. It is also similar to the near eradication of leprosy, another chronic biofilm disease, which had responded to rifampin coupled with dapsone [6].

Patient two had Alzheimer's disease (AD) evidenced clinically by severe dementia along with characteristic (post mortem) pathology. Riviera has shown as many as 25% of patients with AD have associated Lyme spirochetes on PCR of brain samples (75% have dental spirochetes) [7].

Miklossy, in confirming the findings of Macdonald, has cultured *Borrelia burgdorferi*, from AD brains [8,9]. For discussion purposes, with many patients having positive PCRs and cultures of *Borrelia burgdorferi*, we will assume our patient had tertiary Lyme disease.

Tertiary syphilis (general paresis) the prototype spirochete disease has been shown to be identical in pathology to AD [10]. Where Lyme spirochetes have been cultivated from AD brains, it is not unreasonable to postulate that Lyme spirochetes in the brain cause similar clinical disease as does syphilis because of the identical pathological findings seen with the spirochetes (T. pallidum) in syphilis. Syphilis, in all its stages except for tertiary, is curable by penicillin [11]. Further, since no spirochetes are known to be resistant to penicillin, Lyme spirochetes would be similarly eradicated as are luetic spirochetes in all stages save for tertiary. And, most important, even if the penicillin (plus a biofilm disperser) was effective in killing the Lyme spirochetes in tertiary disease; the debris field (Aβ, biofilm remnants, tangles, and other detritus) would be too extensive for the microglia to clear [12]. Hence, treatment of Lyme disease with penicillin must be given prior to the onset of tertiary disease; i.e. before the AD is evident [11].

This identifies a difference in the treatment approach for different forms of tertiary Lyme disease. In Lyme arthritis, the addition of rifampin to a bactericidal antibiotic was curable; without the rifampin, treatment for syphilitic arthritis - "is in the main not encouraging" [13]. With the rifampin, treatment for arthritis in syphilis would likely respond like the Lyme arthritis in our patient. In AD, treatment with a biofilm disperser and penicillin would likely not be effective and possibly would make the situation worse, conceivably even giving the patient a persistent cerebral Herxheimer reaction [14].

## Acknowledgement

All protocols were done with the approval of the Drexel University College of Medicine Institutional Review Board.

# **Conflict of Interest**

None of the authors has any conflicts.

#### References

- Jacovides CL, Kreft R, Adeli B, Hozack B, Ehrlich GD, et al. (2012) Successful identification of pathogens by polymerase chain reaction (PCR)-based electron spray ionization time-of flight mass spectrometry (ESI-TOF-MS) in culture-negative periprosthetic joint infection. J Bone Joint Surg Am 94: 2247-2254.
- Allen HB, Morales D, Jones K, Joshi S (2016) Alzheimer's Disease: A Novel Hypothesis Integrating Spirochetes, Biofilm, and the Immune System. J Neuroinfect Dis 7: 200.
- Baldassarri L, Creti R, Recchia S, Imperi M, Facinelli B, et al. (2006) Therapeutic failures of antibiotics used to treat macrolide-susceptible Streptococcus pyogenes infections may be due to biofilm formation. J Clin Microbiol 44: 2721-2727.
- Zheng Z, Stewart PS (2002) Penetration of Rifampin through Staphylococcus epidermidis biofilms. Antimicrob Agents Chemother 46: 900-903.
- Allen HB, Hossain C, Abidi N, Larijani M, Joshi SG (2017) Penicillin: The Old/New Wonder Drug. Adv Tech Biol Med 5: 197.
- Allen HB, Moschella SL (2017) The Role of Rifampin in Leprosy. JAMA Dermatol 153: 261-262.
- 7. Riviere GR, Riviere KH, Smith KS (2002) Molecular and immunological evidence of oral Treponema in the human brain and their association with Alzheimer's disease. Oral Microbiol Immunol 17: 113-118.
- Miklossy J (2016) Bacterial Amyloid and DNA are Important Constituents of Senile Plaques: Further Evidence of the Spirochetal and Biofilm Nature of Senile Plaques. J Alzheimers Dis 53: 1479-1473.
- 9. MacDonald AB (1988) Concurrent neocortical borreliosis and Alzheimer's disease. Ann NY Acad Sciences 539: 468-470.
- Miklossy J (2015) Historic evidence to support a causal relationship between spirochetal infections and Alzheimer's disease. Front Aging Neurosci 7: 46.
- 11. Allen HB, Hannaway M, Joshi S (2015) Tertiary Treponematosis. J Clin Exp Dermatol Res 6:288.
- 12. Allen HB (2016) Alzheimer's disease: Assessing the Role of Spirochetes, Biofilms, the Immune System, and Beta Amyloid with regard to potential Treatment and Prevention. J Alzheimers Dis 53: 1271-1276.
- 13. http://boneandspine.com/syphilis-of-joints/
- 14. Silberstein P, Lawrence R, Pryor D, Shneir R (2002) A case of neurosyphilis with a florid Jarisch-Herxheimer reaction. J Clin Neurosci 9: 689-690.