



Image Article Open Access

# The Final Diagnosis of this Patient is Tropical Eosinophilia

#### Mohanty D\*

Institute of Immunohaematology, India

### **Clinical Image**

S.K.G., 28 yrs male complained of choking sensation in throat and chest

## Lab Investigation

CBC done shows normocytic and normochromic RBC with raised ESR, Hb 13.5g/dL, TLC:  $11.9 \times 10^3/\mu 1$ , Plt  $196 \times 10^3/c.mm$ , N: 55%, Lymph: 31%, Eosino: 75%, Mono: 2%. Leucocyte alkaline phosphatise (LAP) Score: 106 (Normal 24-180).

### Chest X Ray Pa View

Bilateral Diffuse Pulmonary Reticulonodular Inflitrates with Relative Sparing of Upper Zones.

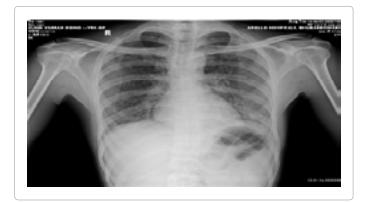

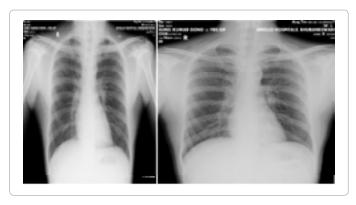

Two month later

Four month later

Rapid complete clearing of lung infiltrate on follow up X ray done at two and four months later.

\*Corresponding author: Mohanty D, Institute of Immunohaematology, India, E-mail: mohantydipika09@gmail.com

Received January 23, 2016; Accepted January 25, 2016; Published January 30, 2016

Citation: Mohanty D (2016) The Final Diagnosis of this Patient is Tropical Eosinophilia. J Thrombo Cir 2: i001. doi: 10.4172/2572-9462.1000i001

**Copyright:** © 2016 Mohanty D. This is an open-access article distributed under the terms of the Creative Commons Attribution License, which permits unrestricted use, distribution, and reproduction in any medium, provided the original author and source are credited.