

Evaluation of a Topical Phenytoin on Gingival Wound Healing

Mehdi Honarparvar

Centro Escolar University Graduation School Manila, Philippines

ABSTRACT

The study aimed to assess the wound healing activity of topical phenytoin on gingival wound healing. In particular, 24 rabbits with the same gender, race and diet were kept in the same environment and were divided into two groups: Twelve for the experimental group and another 12 for the control group. Each rabbit was prepared for surgery. The study concentrated on the clinical analysis in terms of color, size and gross appearance of the sound. Likewise, it also focused on the histopathological appearance of the wound for 1, 2 and 4 weeks with regard to polymorph nuclear cells, fibroblast and epithelialization. Findings related that in terms of color, no significant differences were observed during the 1st, 2nd, and 4th week on both control and experimental group A because the pink color was consistently present. Significant improvement in size from the 1st to 4th week. Meanwhile there was a significant difference in the gross appearance from the 1st to 4th week of the control group because the edema became normal on the 2nd and 4th weeks. It was therefore finished that the experimental group is effective in 1st week decreasing the size, normalizing the gross appearance, decreasing of polyphonuclear cells and increasing epithelialization. On the other hand, it cannot lessen the fibroblast. Finally effect of experimental is almost same on with control after 4th week.

Keywords: Gingival Wound, Topical phenytoin, Histopathology

INTRODUCTION

Proper wound healing processes are important in the prevention of complications (i.e. post-operative infection) which may lead to the formation of scar tissue that compromises esthetics. This would indicate that the acceleration of wound healing might be an important target in medicine. In dentistry, gingival wound healing comprises a series of sequential responses that allow the closure of breaches in the masticatory mucosa. This process is of critical importance to prevent the invasion of microbes or other agents into tissues, avoiding the establishment of a chronic infection. Wound healing may also play an important role during cell and tissue reaction to long-term injury [1]. Wound healing is very important and should always address the needs of the patient, promote normal healing and prevent complications. Dressings applied to acute wounds may require review by the patient themselves so clear instructions are necessary on what to do, when to do it and what should be raised as a concern. Surgical wounds are usually left covered for up to a week after surgery. In the case of graft donor sites, the dressing is left for up to 2 weeks [2].

Phenytoin is an example of agent that has been widely studied for its supposed benefits albeit controversial effects in wound healing. Oral phenytoin is used widely for the treatment of convulsive disorders, particularly as an effective anticonvulsant against tonic – clinic and partial seizures. A common side effect with phenytoin treatment of is the development of fibrous overgrowth of gingival tissues. This apparent stimulatory effect of phenytoin on connective tissue suggests the possibility for its use in wound healing, promoting numerous investigations on its contribution to wound healing processes [3].

METHOD OF RESEARCH

This study utilized the experimental method of research. This methodology relied on random assignment and laboratory controls to ensure the most valid, reliable results. Although the researcher recognized that correlation does not mean causation, experimental designs produce the strongest, most valid results [4].

PROCEDURES OF DATA GATHERING

The test animals in the study were composed of 24 rabbits divided equally into two groups (experimental and control).For the experimental group, 6 rabbits underwent horizontal incision on the upper maxillary anterior labial part while 6 rabbits underwent horizontal incision on the lower mandibular anterior labial part. General anesthesia was then administered in 10 to 15 minutes to the rabbits. After this, sterile water was utilized in cleaning

Correspondence to: Honarparvar M, Centro Escolar University Graduation School Manila, Philippines, Email: mhonarparvar23@sina.com Received: January 21, 2021, Accepted: February 15, 2021, Published: February 22, 2021

Citation: Honarparvar M (2021) Evaluation of a Topical Phenytoin on Gingival Wound Healing. 11:580. doi: 10.35248/2161-1122.20.11.580

Copyright: © 2021 Honarparvar M. This is an open-access article distributed under the terms of the Creative Commons Attribution License, which permits unrestricted use, distribution, and reproduction in any medium, provided the original author and source are credited.

Honarparvar M

the affected area and then 1% phenytoin was applied. The same protocol was applied for the control group except for the topical PHT application [5].

For the first, second and fourth weeks, 24 test animals respectively were sent to the laboratory. Likewise, per any week 4 rabbits from the experimental as well as 4 other rabbits from the control group were introduced. They were all observed from first to four weeks in the laboratory for histological and clinical analysis [6].

PHENYTOIN PREPARATION

Preparation of phenytoin muco adhesive paste 1% Phenytoin muco adhesive paste 1% was prepared. As part of the preparation of this, 1 mg of phenytoin capsule was mixed with 100 mg of muco adhesive paste compositions (including polyethylene LD, liquid paraffin, gelatin powder, lemon pectin powder, sodium carboxy methylcellulose powder, equal from each one). The resulting paste was deposited into 100 mg tubes [7] (Figure 4).

RESULTS

Figure 1 demonstrates the comparison of clinical analysis of color between control and experimental groups on the 1st, 2nd, and 4th weeks' observation. No significant differences were observed with p-value above 0.05 (p=1.00) at all observations.

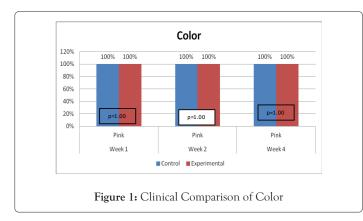

Figure 2 displays the comparison of clinical analysis of size between control and experimental groups on the 1st, 2nd, and 4th week's observation. No significant differences were observed on 2nd and 4th week with p-value above 0.05 (p=1.00). However, significant differences were observed on week 1 (p=0.017)

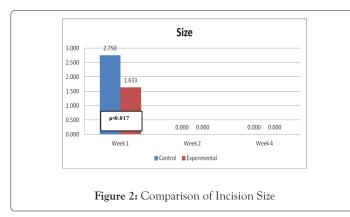

Figure 3 shows the comparison of clinical analysis of gross appearance between the control and experimental groups on the 1st, 2nd, and 4th week's observation. No significant differences were observed on 2nd and 4th week with p-value above 0.05 (p=

1.00). Statistically-significant differences were observed on week 1 (p=0.005) only [8].

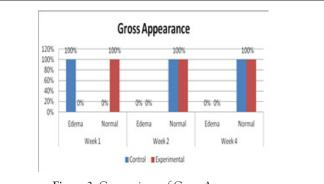

Figure 3: Comparison of Gross Appearance

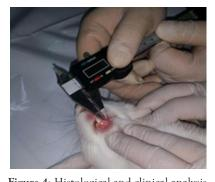

Figure 4: Histological and clinical analysis

Figure 5 shows the comparison of histologic counts of polymorphonuclear cells between the control and experimental groups on the 1st, 2nd, and 4th weeks' observation. No significant differences were observed within all the observation periods (p= 0.102, 1.000, 1.000) [9].

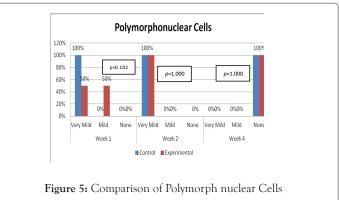

Figure 6 presents the comparison of histologic analysis of fibroblast count between the control and experimental groups on 1st, 2nd, and 4th weeks observation. Significant differences on fibroblast numbers were seen between the 2 groups on the 1st and 2nd weeks of observation (p=0.005).

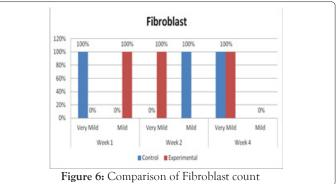

Honarparvar M

Figure 7 shows the comparison of histopathological analysis of epithelialization between control and experimental groups on 1st, 2nd, and 4th week's observation. No significant differences were observed on 2nd and 4th weeks (p=1.00). Significant differences were only observed on week 1 (p=0.018) [10].

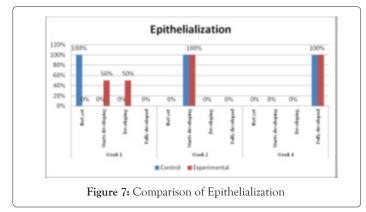



HISTOLOGICAL ANALYSIS

Inconsistent results were seen in the analysis of the fibroblast presence. For the control group, an expected increase in fibroblast count was noted from the 1st to the 2nd week, in accordance with physiologic remodeling of the epithelium following injury. But on the 3rd week, very minimal fibroblasts were seen compared to the previous (2nd) week. A comparison of the fibroblast count of the 1st week shows a significant difference (p=0.005) in favor of the PHT-treated group. This phenomenon can be attributed to PHT's (Figure 8) well-documented induction of hyper proliferation of fibroblast cells, with concomitant increase in collagen production [11]. However, more fibroblasts were seen on the control group on the 2nd week. The inability of the test group to maintain the increased fibroblast production might be due to the localized (i.e. non-systemic) and single-dose application of PHT, leading to minimal concentrations of the drug, with an accompanying short duration of activity. Analysis of the samples showed an expected decrease (albeit minimal) in the numbers of polymorph nuclear cells (PMN) for both control & test groups following incision (from the 1st to the 2nd week), followed by a sharp reduction, with no

OPEN OACCESS Freely available online

histologically-visible cells in the 4th week. However, no differences in the amount of the said decrease in PMN cells were found between the 2 groups, despite the findings of some studies that document phenytoin's immunosuppressive activity [12].PHT's reported acceleration of healing of epidermal wounds has been associated with its interaction with glucose transporter protein-1 (GLUT-1) presence in the epidermal basal layer. Oral epithelium lacks this said protein, which might in turn affect the longevity and/or effect of PHT on wound healing of this particular epithelium [13, 27].

CLINICAL ANALYSIS

Clinical analysis of the color of the tissues surrounding the incisions show no differences between the 2 groups at all weekly intervals (p=1.00). Several studies on PHT's acceleration of wound healing on the epidermis characterize the said wounds as either being the result of traumatic injuries (i.e. accidents) or pathologies (i.e. leprosy) [14,23]. The experimental wounds in this study were single linear incisions made by a scalpel blade for both control and test groups; the surrounding tissues were not subjected to any form of trauma. As such, the gross appearance of the surrounding tissues appeared to be of the same quality clinically, despite the increased fibroblast proliferation in the test group (as seen histologically at the first week of observation) [15].

Comparison of the size of the incisions show a significant difference in the decrease in size between both groups at the 1st week (p=0.017), with the test group exhibiting a shorter incision 1 week post-operatively. A possible mechanism behind this is PHT's stimulation of fibroblast proliferation with accompanying reduction of collagenase activity [16,22]. No differences were seen among the 2 groups at the 2nd and 4th week observation period since by that time, all the wounds have already healed superficially (i.e. clinically) [17]. Further analysis of the gross appearance of the incisions at the same observation periods reveals the same pattern. During the 1st week, all samples from the control group showed clinical signs of edema compared to the PHT group (p=0.005) [18-23].

CONCLUSIONS

Within the limitations of this study, although there were initial differences in epithelialization, number of polymorph nuclear cells and fibroblasts, color, size and gross appearance, both groups displayed essentially the same features with regards to their wound healing capacities after 4 weeks. Within this context, a single application of 1% topical phenytoin show improved efficacy on wound healing.

REFERENCES

- Alberts B, Johnson A, Lewis J, Raff M, Roberts K, and Walter P. Ibroblasts and Their Transformations: The Connective-Tissue Cell Family. Mol Bio Cell. 2002: 4.
- Aly MM. Valuation Of The Efficacy Of Topical Phenytoin In Management Of Different Types Of Skin Ulcers El-Minia Med Bull. 2007;18: 2.
- Anstead GM, Hart LM, Sunahara JF, and Liter ME, Phenytoin in wound healing. Ann Pharmacol. 1996; 30:768-75.
- Arya R, Gulati S, Kabra M, Sahu JK, Kalra V. Folic acid supplementation prevents phenytoin-induced gingival overgrowth in children. Publication date & source: Neurology. 2011; 76:1338-43.

OPEN CACCESS Freely available online

Honarparvar M

- 5. Bhatia a, Prakash S.(2004) Topical Phenytoin for Wound Healing. Dermatology online Journal. 2004; 10:5.
- 6. Bhatia A,Nanda S,Gupta U, Gupta S, Reddy BSN. Topical phenytoin suspension and normal saline in the treatment of leprosy trophic ulcers: a randomized double/blind comparative study. 2004.
- Baharvand M, Mortazavi A, Mortazavi H, Yaseri M. Re-evaluation of the first phenytoin paste healing effects on oral biopsy ulcers. Annals of Medical and Health Sciences Research.2014; 4:858-862.
- Baharvand M, Sarrafi M, Alavi K, Jalali Moghaddam E. Efficacy of topical phenytoin on chemotherapy-induced oral mucositis; a pilot study. Daru. 2010;18:46-50.
- Bhattacharya R, Xu F, Dong G, Li S, Tian C, Ponugoti B, Graves DT.Effect of Bacteria on the Wound Healing Behavior of Oral Epithelial Cells. Published: 2014;89:475.
- 10. Bishop A. The importance of effective wound care. 2015.
- Carriel V, Garzón I, Alaminos M, and Cornelissen M. Histological assessment in peripheral nerve tissue engineering. Neural Regen Res. 2014;9: 1657–1660.
- Firmino F, de Almeida AMP, Silva RDJ, Alves GDS, Grandeiro DS, Penna LHG. Scientific production on the applicability of phenytoin in wound healing. Rev esc. Enferm. 2014;48:1.
- 13. Flanagan M. Improving accuracy of wound measurement in clinical practice. Ostomy Wound Manage. 2003;49:28-40.
- 14. Gan L, Fagerholm P, Kim HJ. Effect of Leukocytes on Corneal Cellular Proliferation and Wound Healing Investigative. Ophthalmology & Visual Science. 1999;40: 3.
- 15. Hallmon WW, Rossmann JA. The role of drugs in the pathogenesis of gingival overgrowth A collective review of current concepts. Periodontology.

2000;45:23-27.

- Hasamnis AA, Mohanty BK, Muralikrishna, Patil S. Evaluation of Wound Healing Effect of Topical Phenytoin on Excisional Wound in Albino Rats. J Young Pharm. 2010;2(1): 59–62.
- Hemmati AA, Forushani HM, Asgari HM. Wound Healing Potential of Topical Amlodipine in Full Thickness Wound of Rabbit. J Nat Pharm Prod. 2014; 9(3): e15638.
- Kadkhodazadeh M, Khodadoustan A, Seif N, Reza Amid R. Effects of 1% Topical Phenytoin Suspension on the Donor Site Pain and WoundSizeafterFree Gingival Grafts. J Dent Sc. 2012; 29(5):366-372
- 19. Kamalinejad A, and Ibrahimov R, (2013), Evaluation of a topical application containing Phenytoin and Solcoseryl on gingival surgical wound healing. JIDA . J Ind Den Associ. 7; 6.
- Kapoor R. Phenytoin May Have Applications for Multiple Sclerosis Neurology Advisor National Hospital for Neurology and Neurosurgery in London. 2015.
- Lazarus GS, Cooper DMM Knighton DRM Margolis DJM Percoraro REM Rodeheaver GM Robson MC. Definitions and guidelines for assessment of wounds and evaluation of healing. Wound Repair Regen. 1994;2:165-70.
- 22. Légaré JF, Oxner A, Heimrath O, Issekutz T. Infiltration of polymorphonuclear cells into the post-ischaemic myocardium is dependent on II2 and II4 integrins. Int J Exp Pathol. 2007; 88(4): 291–300.
- Lodha SC, Lohiya ML, Vyas MCR, Sudha Bhandari Goyal RR, Harsh MK. Role of phenytoin in healing large abscess cavities. Br J Surg. 1991; 78:105-8.