

Journal of Clinical and Experimental Pharmacology

**Research Article** 

**Open Access** 

# Effects and Interactions of Ginger and Propranolol in Pre-Hepatic Portal Hypertensive Rats

## Ahmed A Abdelsameea\*, Sohair S El-menshawy, Hepa F Pasha and Mahmoud W Emara

Pharmacology, Biochemistry and Pathology departments, Faculty of Medicine, Zagazig University, Zagazig, Egypt

## Abstract

**Background and Aim:** Portal hypertension (PHT) is a frequent sequel of liver fibrosis and cirrhosis. Propranolol is commonly used for lowering portal pressure and preventing variceal bleeding. The hepato-protective effect of ginger has been reported. The aim of this study is to assess the effects and interactions of ginger and propranolol in prehepatic PHT in male albino rats.

**Materials and Methods:** Adult male albino rats were divided into 3 main groups. The first group: control rats. The second group: sham-operated rats and third group: pre-hepatic portal hypertensive rats induced by partial portal vein ligation (PPVL). The third group is subdivided into subgroup: untreated-PPVL group and subgroups 2-6 were treated with propranolol 75 mg/Kg; ginger 90 mg/kg; 180 mg/Kg; ginger 90 mg/kg plus propranolol 75 mg/kg, and ginger 180 mg/kg plus propranolol 75 mg/kg, respectively. The portal pressure was measured in all groups then rats were sacrificed and blood samples were collected for estimation of alanine aminotransferase (ALT) and alkaline phosphatase (AP) levels then hepatic as well as gastro-intestinal tissues were obtained for histopathological examination.

**Results:** Ginger, propranolol and in combinations decreased the elevated portal pressure and histopathological score in the liver and esophagus. Administration of ginger and ginger-propranolol combinations decreased the latter score in stomach and intestine as well as the ALT level while AP level was reduced by ginger 90 mg/kg alone and in combination with propranolol.

**Conclusion:** Ginger and propranolol had protective effects against PHT and the related hepatic as well as esophageal histopathological changes. Ginger and ginger-propranolol combinations reduced ALT and AP levels as well as histopathological scores of stomach and intestine.

Keywords: Ginger; Propranolol; Portal hypertension; Portal vein ligation

## Introduction

Portal hypertension (PHT) plays an important role in the natural history of cirrhosis, and is associated with several clinical consequences [1]. It is an increase in pressure in portal vein and its tributaries and patients with portal pressure above 12 mm Hg are prone to the development of complications [2]. Partial portal vein ligation (PPVL) is one of the most commonly used methods in induction of pre-hepatic PHT. Portal vein ligation induces marked elevation of alanine aminotransferase (ALT) level [3]. The increase in serum alkaline phosphatase (AP) is associated with liver disease and refers to intra or extra hepatic cholestasis and some destruction of hepatic cell membrane [4]. Propranolol is a competitive non-selective  $\beta$  blocker; it is used in treatment of PHT and showed a beneficial effect in prevention of variceal bleeding and re-bleeding [5]. Propranolol decreases portal pressure by decreasing cardiac output ( $\beta$ 1 blocking action) and prevent splanchnic vasodilatation ( $\beta$ 2 blocking effect) [6].

Ginger had been traditionally used in treatment of nausea and vomiting, inflammatory conditions and to support circulatory and immune system [7]. Sahebkar [8] reported that, due to antiinflammatory and anti-oxidant effects of ginger, it showed promising results in non-alcoholic fatty liver disease.

The aim of this work is to assess the prophylactic effect of ginger on PHT and its interactions with propranolol on the experimentallyinduced PHT in adult male albino rats.

## Materials and Methods

**Drugs and chemicals:** Ginger (*Zingiber officinale*), powder, MEPACO-Egypt, Enchas Al- raml, Al-sharkeiya, Egypt, Propranolol hydrochloride, powder, Sigma St. Louis, MO. USA, Ethyl carbamate

(Urethane), crystals, Prolabo, Paris, France, Ketamine Hydrochloride, vial Troikaa Pharmaceuticals Ltd. Gujarat, India, Normal saline, 0.9%,Elmottahedoon CO, Tenth of Ramadan City, Egypt, Haematoxlin and eosin (Sigma St. Louis, MO. USA).

### Animals

Adult male albino rats weighing 180-200 gm were obtained from faculty of veterinary medicine animal house, Egypt. These animals were housed under hygienic and standard environmental conditions ( $22 \pm 1^{\circ}$ C) and 12 h light-dark cycle. They were allowed free access to food and water ad-libitum. The animals were deprived of food but allowed free access to tap water for 24 h prior to the experiment.

#### Induction of pre-hepatic portal hypertension

Partial portal vein ligation (PPVL) model has been performed in this study as described by CastaAeda et al. [9]. Rats were anesthetized with ketamine hydrochloride (75-100 mg/kg, IM). Portal vein trunk is freed from the surrounding tissues after midline abdominal incision was made, and a ligature of 4-0 silk was placed around the vein. A 20-gauge, blunt-end needle was placed alongside the vein and the ligature tied incompletely to the needle and vein. The subsequent removal of the needle was establishing a calibrated stenosis of the portal vein that had

\*Corresponding author: Ahmed A Abdelsameea E, Faculty of Medicine, Zagazig University, Zagazig, Egypt, Tel: 00201228588076; E-mail:ahmedma\_72@yahoo.com

Received: June 03, 2015; Accepted: June 27, 2015; Published: June 30, 2015

**Citation:** Abdelsameea AA, El-menshawy SS, Pasha HF, Emara MW (2015) Effects and Interactions of Ginger and Propranolol in Pre-Hepatic Portal Hypertensive Rats. Clin Exp Pharmacol 5: 179. doi:10.4172/2161-1459.1000179

**Copyright:** © 2015 Abdelsameea AA et al. This is an open-access article distributed under the terms of the Creative Commons Attribution License, which permits unrestricted use, distribution, and reproduction in any medium, provided the original author and source are credited.

Citation: Abdelsameea AA, El-menshawy SS, Pasha HF, Emara MW (2015) Effects and Interactions of Ginger and Propranolol in Pre-Hepatic Portal Hypertensive Rats. Clin Exp Pharmacol 5: 179. doi:10.4172/2161-1459.1000179

the diameter of the needle. Then the abdominal incision was closed in two layers by using 2-0 silk ligature. Sham rats underwent an identical procedure except that portal vein was isolated but not stenosed. Each rat was injected with 0.5 mL of benzyl-penicillin (diluted in 4 mL distilled water) for 3 days to avoid infection. Hence, formation of collaterals occurs as early as 12 days after portal vein obstruction and the average time to formation is approximately 5 weeks, [10] the portal pressure measurements, biochemical analysis and histopathological specimens were done after 6 weeks after ligation of portal vein.

#### Portal pressure measurement

Six weeks after PPVL, the rats were an esthetized with urethane (1.3 gm/kg IP as 25% freshly prepared solution) [11]. A midline abdominal incision was made then the ileocolic vein was cannulated with polyethylene tubing (PE-50) to measure portal venous pressure through pressure transducer "'PT<sub>400</sub>" that was attached to FC<sub>137</sub> strain gauge coupler of oscillograph 400 MD 4C (Palmar–Bioscience) [12] .

#### **Biochemical tests**

Blood was collected by direct cardiac puncture. Blood samples were kept at room temperature for 30 min and underwent 15 min of centrifugation at  $1,500 \times \text{g}$ , then serum was separated and transferred to sterile polypropylene tubes and frozen at -40°C until levels of alanine aminotransferase (ALT) and alkaline phosphatase (AP) were estimated. AP was measured by colorimetric kinetic method [13] and ALT by colorimetric method [14].

#### Histopathological examination

Tissues from the involved animals including liver, lower third of esophagus, fundus of the stomach and suspected lesions of the intestine were taken and fixed in buffer formalin (10%) which stabilizes the tissues to prevent decay. The formalin fixed tissues were paraffin embedded, and prepared as 5-µm-thick sections. For light microscopic examination, all tissues were stained with H and E and the specimens were evaluated for the presence of inflammatory cell infiltrate, hepatocyte death and necrosis by the method of Batts and Ludwig [15]. (Table 1,2)

## **Experimental design**

Propranolol and gingers were freshly prepared in distilled water to be administered at a volume of 1ml/100gm rat orally once daily. After 1 week of acclimatization, rats were randomized and separated into 3 main groups: (1) Control rats (n=6), (2) Sham operated rats (n=6), and (3) Pre-hepatic portal hypertensive rats induced by regulated prehepatic PVL (n=48) as described above [16,17]. The third group was subdivided into 6 equal subgroups. Subgroup (1): received distilled water (untreated PPVL-group); Subgroup (2) received propranolol, 75 mg/kg [18], Subgroup (3) received ginger, 90 mg/kg; Subgroup (4) received ginger, 180 mg/kg; Subgroup (5) received ginger, 90 mg plus propranolol, 75 mg/kg.

Propranolol administration was started one day before PPVL [19]. Ginger doses were given for 30 days before PVL [20]. After PPVL propranolol and ginger administration were continued for 6 weeks.

#### Statistical analysis

Results were expressed as mean  $\pm$  SE. Statistical evaluation was done using one-way analysis of variance (ANOVA), and least significant difference "LSD" multiple comparison test using SPSS software version 14, SPSS Science, Chicago, IL, USA. Values of P < 0.05 were considered

## significant [21].

All experimental procedures were approved by the local authorities at the Faculty of Medicine, Zagazig University, Egypt (Ethical Committee for Animal Handling at Zagazig University, ECAHZU).

## Results

The portal pressure and serum levels of ALT and AP were significantly increased in PVL-untreated group compared with control and sham-operated groups. The latter group didn't have significant changes in the portal pressure or serum levels of ALT and AP compared with control group. Administration of propranolol, ginger (90, 180 mg/kg) or ginger-propranolol combinations significantly decreased the portal pressure (P < 0.05) in relation to PVL-untreated group. There were no significant differences between propranolol, ginger and the combination groups. (Table 3)

Regarding ALT, its level was significantly decreased after administration of ginger (90, 180 mg/kg) and ginger (90, 180 mg/kg)-propranolol combinations (P < 0.05) in relation to PVL-untreated group. There were no significant differences between ginger and ginger-propranolol combination groups. (Table 3)

Administration of ginger 90 mg/kg alone and in combination with propranolol significantly reduced the serum level of AP (P < 0.05) in relation to PVL-untreated group. However there was no significant difference between ginger 90 mg/kg and ginger 90 mg/kg-propranolol groups. (Table 1)

The mean values of liver and gastrointestinal histopathological score were increased in PPVL-untreated rats in relation to control and sham-operated groups. There was no significant difference between sham and control group. In the liver, the histopathological score was significantly decreased after administration of propranolol, ginger and ginger-propranolol combinations (P < 0.05) in relation to PVL-untreated group. There were no significant differences between propranolol, ginger and the combination groups. (Table 4 and Figure 1)

In the esophagus, the histopathological score was significantly decreased after administration of propranolol, ginger or gingerpropranolol combinations (P < 0.05) in relation to PVL-untreated group. There were no significant differences between propranolol, ginger and the combination groups. (Table 4 and Figure 2)

In the stomach, and intestine the latter score was significantly decreased after administration of ginger (90, 180 mg/kg) or ginger (90, 180 mg/kg)-propranolol combinations (P < 0.05) in relation to PVL-untreated group. There were no significant differences between ginger and the combination groups. (Table 4 and Figures 3,4).

## Discussion

Partial-PVL model has been widely used in the study of the pathophysiology of PHT [22]. This model was utilized in this study to investigate the effect of ginger and its interaction with propranolol which is commonly used in PHT treatment. The PPVL-untreated group showed significant elevation in the portal venous pressure which could be explained by mechanical obstruction of the portal flow [23].

Pre-hepatic PHT and its complications could be considered as a consequence of inflammatory and metabolic disorder [24]. Proand anti-inflammatory mediators like nitric oxide (NO) and tumor necrosis factor  $\alpha$  (TNF- $\alpha$ ), are released from the gut and the liver in PHT [25]. NO and its possible interaction with prostaglandin I<sub>2</sub> (PGI<sub>2</sub>)

Page 3 of 4

Grade	Portal/periportal activity	Lobular activity	
0	None	None	
1	Portal inflammation	Inflammation but no necrosis	
2	Mild piecemeal necrosis	Focal necrosis or acidophil bodies	
3	Moderate piecemeal necrosis	Severe focal cell damage	
4	Severe piecemeal necrosis	Damage includes bridging necrosis	

#### Table 1: Grading system for liver pathology [16].

-		
Grade	Description	
1	Minimal (cellular infiltration).	
2	Mild (inflammatory cellular infiltration, dilated vessels).	
3	Moderate (lymphocytic cell infiltration, congested blood vessels, cherry red spots)	
4	Marked (cellular infiltration, congested tortuous blood vessels in mucosa and sub-mucosa with edema, erosion)	

ked (cellular infiltration, congested tortuous blood vessels in mucosa and sub-mucosa with edema, erosion)

Table 2: Grading system for gastroenteropathy [17].

Parameters	Portal pressure (mmHg)	Serum ALT (U/ml)	Serum AP (IU/L)
Control	16.34 ± 1.09	23.5 ± 2.9	98.2 ± 14.4
Sham	17.08 ± 1.16	23.5 ± 2.9	98.2 ± 14.4
PVL-untreated	30.4 ± 0.84°	43.8 ± 4. 9°	$164.8 \pm 46.5^{\circ}$
Propranolol	21.1 ± 1.23 <sup>#</sup>	37 ± 5.3 <sup>-</sup>	150.3 ± 13 <sup>-</sup>
Ginger (90 mg/kg)	22.6 ± 1.72#	27.8 ± 1.5 <sup>#</sup>	80 ± 12.4#
Ginger (180 mg/kg)	22.9 ± 1.19 <sup>#</sup>	29.7 ± 2.9 <sup>#</sup>	151.6 ± 15.2°
Ginger (90 mg/kg) + Propranolol	18.08 ±0.84#	28.5 ± 2.6*	100 ± 4.4#
Ginger (180 mg/kg) + Propranolol	20.17 ± 0.75#	30.5 ± 3#	142 ± 33.6*

ALT: Alanine aminotransferase, AP: alkaline phosphatase, PVL: Portal vein ligated.

Results are presented as the mean ± S.E.M.

Significantly different from the corresponding mean value of control and sham group at P<0.05.

\* Significantly different from the corresponding mean value of PVL-untreated group and other treatment groups at P<0.05.

Table 3: Effect of oral administration of ginger, propranolol or both on portal pressure and liver enzymes levels in portal vein-ligated rats.

Organ	Liver	Esophagus	Stomach	intestine
Control	0.54 ± 0.08	0.63 ± 0.12	0.68 ± 0.09	0.52 ± 0.11
Sham	0.67 ± 0.13	0.67 ± 0.13	0.67 ± 0.13	0.67 ± 0.13
PVL-untreated	3.17 ± 0.22*	3 ± 0*	3 ± 0*	3 ± 0*
Propranolol (75 mg/kg)	2 ± 0. 17#	2 ± 0.17#	2.33 ± 0.21*	2.33 ± 0.2*
Ginger(90 mg/kg)	2.33 ± 0.21#	2 ± 0.17#	1.5 ± 0.22#	1.5 ± 0.22#
Ginger(180 mg/kg)	2.33 ± 0.31#	2 ± 0#	2 ± 0.17#	2 ± 0.17#
Ginger (90 mg/kg) + Propranolol	2 ± 0. 17#	1.5 ± 0.22#	1.33 ± 0.21#	1.33 ± 0.21#
Ginger (180 mg/kg) + Propranolol	2 ± 0. 21#	1.33 ± 0.21#	2 ± 0.17#	2 ± 0.17#

PVL: Portal vein ligated.

Results are presented as the mean ± S.E.M.

\*Significantly different from the corresponding mean value of control and sham group at P<0.05.

# Significantly different from the corresponding mean value of PVL-untreated group and other treatment groups at P<0.05.

Table 4: Effect of oral administration of ginger, propranolol or both on histopathological score in the liver, esophagus, stomach and intestine in PVL rats.

is responsible for splanchnic vasodilatation and the maintenance of hyper dynamic circulation [26,27]. Moreover, the changes in the type and amount of intestinal micro flora predispose to liver cirrhosis and hepatic encephalopathy [28].

In the present study, propranolol produced significant reduction in portal pressure. The mechanistic explanation of this effect could be attributed to both  $\beta 1$  and  $\beta 2$  blocking action with subsequent decrease in cardiac output and reduction of splanchnic blood flow due to splanchnic vasoconstriction respectively [29]. Parez-Paramo et al. [30] suggested that propranolol could also decrease portal pressure by its ability to attenuate the bacterial translocation.

As regarding the effect of ginger on portal pressure, the results of present work showed that, the utilized doses significantly reduced the portal pressure. This effect might be attributed to reduction of NO and PG production within the splanchnic circulation. [31] Moreover, ginger could decrease the inflammatory mediators like TNF- $\alpha$ , interleukin-1 $\beta$  (IL-1 $\beta$ ), carbon monoxide (CO) and IL-10 [25]. In the same context, the potential antimicrobial effect of ginger [32] as well as inhibition of angiogenesis [33] could share in the reduction of portal pressure.

In this study, co-administration of ginger with propranolol decreased the portal pressure. The latter effect was non-significantly different from that obtained with propranolol alone. This effect means that ginger mechanisms of lowering the elevated portal pressure did not synergize propranolol effect on the portal pressure.

The histological examination of liver of pre-hepatic portal hypertensive rats showed cellular infiltration, congested sinusoids and occasionally extended to areas of focal damage and necrosis. The exact mechanisms of liver histopathological changes in portal hypertension

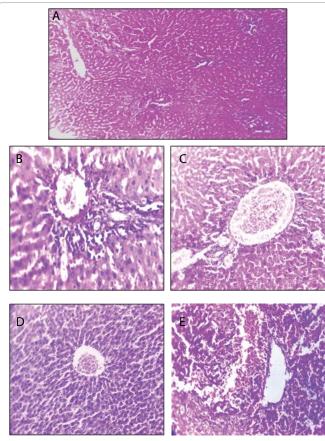

Figure 1: Photomicrographs for the hepatic pathological results: (A) normal hepatic tissue, (B) score-1, (C) score-2, (D) score-3, (E) score-4 (H and E  $\times$  400).

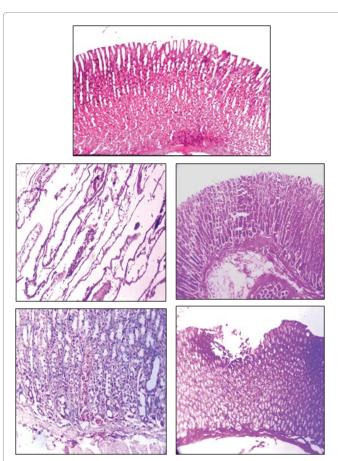

Figure 3: Photomicrographs for the gastric histopathological results: (A) normal gastric tissue, (B) score-1, (C) score-2, (D) score-3, (E) score-4 (H and E  $\times$  400).

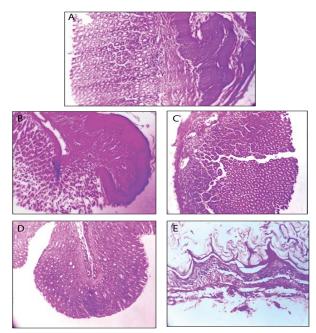

Figure 2: Photomicrographs for the esophageal histopathological results: (A) normal esophageal tissue, (B) score-1, (C) score-2, (D) score-3, (E) score-4 (H and E  $\times$ 400).

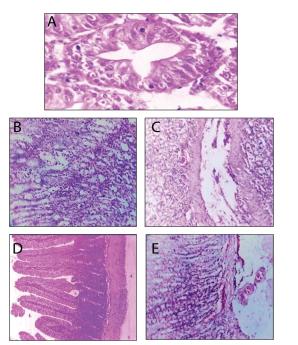

**Figure 4:** Photomicrographs for the intestinal histopathological results: (A) normal intestinal tissue, (B) score-1, (C) score-2, (D) score-3, (E) score-4 (H and E × 400).

are not fully understood but there are some possible explanations; reduced portal blood flow causing hypoxia that induces mitochondrial dysfunction in the extra-hepatic portal obstruction in rats [34] and the increased level of TNF- $\alpha$ , IL1 $\beta$  and NO in the liver in pre-hepatic portal hypertensive rats [35]. The disturbance in liver function tests in the PPVL-untreated group supports the results of histological examination.

The current study demonstrated that propranolol significantly reduced liver pathological changes in comparison to PPVL-untreated group. These results are in agreement with Sigala et al. [36] who reported that sympathetic nervous system (SNS) signaling regulates hepatic fibrogenesis through effects on hepatic stellate cells (HSC), in which SNS activation accelerates progression of NAFLD. PHT in rat shows persistent splanchnic alterations related to the elevated pressure and produces changes in the metabolism of lipids and carbohydrates that could be involved in the development of liver steatosis [25].

Ginger significantly reduced liver pathological and biochemical changes in relation to PPVL-untreated group. These results are in parallel with that reported by Habib et al. [37] who reported that the *6-gingerol* and *6-paradol* (ingredients of ginger) showed a strong anti-inflammatory activity and ability to suppress the TNF- $\alpha$  production in rats. Sahebkar [8] reported that ginger has been suggested to prevent NAFLD or suppress its progression not only though down-regulation of pro-inflammatory cytokines but also by sensitizing insulin effects, promoting antioxidant effects and reducing hepatic triglyceride content which can prevent steatosis.

In the present study, ginger but not propranolol administration significantly decreased the elevated ALT levels. The AP level was decreased after administration of ginger 90 mg/kg only or in combination of propranolol but not with either ginger 180 mg/kg or propranolol. These results explored that ginger has hepato-protective effect, more at the lower dose. The difference between ginger and propranolol effect on ALT and AP levels could reside in the strong anti-inflammatory activity of ginger and its ability to suppress the TNF-a production [37], the pro-inflammatory cytokines as well as promoting antioxidant effects. <sup>[8]</sup> Decline in these effects with increasing the dose of ginger and their absence with propranolol administration could explain why ginger, especially the small dose, decreased ALT and AP enzymes.

In the present investigations, the histological examination of esophagus, stomach and intestine in pre-hepatic portal hypertensive rats, revealed lymphocytic cellular infiltration, edematous mucosa, erosions with dilated tortuous vessels. The possible causes of these changes include ischemia/reperfusion with subsequent production of oxidative and nitrosative stress factors, [38] and locally released mediators cause vasodilatation as well as angiogenesis [39].

The results of the present study showed that, ginger administration significantly reduced the histopathological changes in the esophagus, stomach and intestine while; propranolol reduced these changes in the esophagus only in relation to PPVL-untreated group.

The protective effect of propranolol on portal hypertensive enteropathy is a matter of controversy. Rafailidis et al. [40] reported that early propranolol administration at a dose of 30 mg/kg/day prevents portal hypertensive vasculopathy in rats and explained this by its ability to decrease portal pressure gradient and inhibit angiogenesis. On the other hand, study by Fizanne et al. [41] showed that long-term administration of propranolol (75 mg/Kg/day) is model dependent; reducing portal pressure and improved hemodynamic changes in carbon tetrachloride model while in bile duct-ligated model the This controversy may explain the significant reduction in esophageal changes which related mainly to the ability of propranolol to decrease portal pressure, while in stomach and intestine there were higher density of bacterial translocation.

In case portal hypertensive gastroenteropathy, protective effect of ginger could be attributed to its anti-inflammatory effect as well as, the antimicrobial activity that antagonize bacterial translocation [31].

Co-administration of propranolol with ginger 90 mg/Kg/day showed significant reduction of gastric and intestinal pathological changes in comparison to propranolol group indicating the potential value of its co-administration with propranolol in portal hypertensive enteropathy. The greater value of combination of propranolol with the smaller dose (90 mg/Kg/day) of ginger might refer to its better antiinflammatory effect as well as antimicrobial activity than the higher dose.

## Conclusion

Ginger has a prophylactic effect on the portal hypertension by decreasing portal pressure and reducing its complications. Ginger and in combination with propranolol had better gastrointestinal histopathological score and biochemical tests than propranolol alone.

#### References

- Siramolpiwat S (2014) Trans jugular intrahepatic Porto systemic shunts and portal hypertension-related complications. World J Gastroenterol 20: 16996-17010.
- D'Amico G, Garcia-Tsao G, Pagliaro L (2006) Natural history and prognostic indicators of survival in cirrhosis: a systematic review of 118 studies. J Hepatol 44: 217-231.
- Ahmed AF, El-Maraghy NN, Abdel Ghaney RH, Elshazly SM (2012) Therapeutic effect of captopril, pentoxifylline, and cordyceps sinensis in pre-hepatic portal hypertensive rats. Saudi J Gastroenterol 18: 182-187.
- Mohd A, Marghoob H, Abdelmarouf H M (2013) Comparative Levels of ALT, AST, ALP and GGT in Liver associated Diseases. Euro J Exp Bio 3:280-284
- Baik SK, Choi YJ Kim KH (2003) The effects of propranolol on portal pressure in cirrhotic patients with portal hypertension. Korean Journal of Medicine 64:639–646.
- Wang DW, Mistry AM, Kahlig KM, Kearney JA, Xiang J, et al. (2010) Propranolol blocks cardiac and neuronal voltage-gated sodium channels. Front Pharmacol 1: 144.
- 7. White B (2007) Ginger: an overview. Am Fam Physician 75: 1689-1691.
- Sahebkar A (2011) Potential efficacy of ginger as a natural supplement for nonalcoholic fatty liver disease. World J Gastroenterol 17: 271-272.
- CastaÃeda B, Debernardi-Venon W, Bandi JC, Andreu V, Pérez-del-Pulgar S, et al. (2000) The role of portal pressure in the severity of bleeding in portal hypertensive rats. Hepatology 31: 581-586.
- de Franchis R, Primignani M (2001) Natural history of portal hypertension in patients with cirrhosis. Clin Liver Dis 5: 645-663.
- Rafailidis S, Ballas K, Psarras K, Pavlidis T, Emoniotou E, et al. (2008) Effect of early bosentan administration on the development of esophageal varices in cirrhotic rats: experimental study in Wistar rats. J Gastroenterol 43: 897-904.
- MÃndez-Lapez M, Mandez M, SÃinchez-Patain F, Casado I, Aller MA, et al. (2007) Partial portal vein ligation plus thioacetamide: a method to obtain a new model of cirrhosis and chronic portal hypertension in the rat. J Gastrointest Surg 11: 187-194.
- Kim HJ, Zhao H, Kitaura H, Bhattacharyya S, Brewer JA, et al. (2006) Glucocorticoids suppress bone formation via the osteoclast. J Clin Invest 116: 2152-2160.

- Bergmeyer HU, Scheibe P, Wahlefeld AW (1978) Optimization of methods for aspartate aminotransferase and alanine aminotransferase. Clin Chem 24: 58-73.
- 15. Batts KP, Ludwig J (1995) Chronic hepatitis: An update on terminology and reporting. Am J Surg Pathol 19: 1409-1417.
- Scheuer PJ (1991) Classification of chronic viral hepatitis: a need for reassessment. J Hepatol 13: 372-374.
- Stewart CA, Sanyal AJ (2003) Grading portal gastropathy: validation of a gastropathy scoring system. Am J Gastroenterol 98: 1758-1765.
- Lin HC, Soubrane O, Cailmail S, Lebrec D (1991) Early chronic administration of propranolol reduces the severity of portal hypertension and portal-systemic shunts in conscious portal vein stenosed rats. J Hepatol 13: 213-219.
- Huang YT, Cheng YR, Lin HC, Hou MC, Lee SD, et al. (1998) Hemodynamic effects of eight-day octreotide and propranolol administration in portal hypertensive rats. Dig Dis Sci 43: 358-364.
- El-Menshawy SS, Mobasher AA, Awad IA, Emara MW (1999) Evaluation of prophylactic and therapeutic effect of ginger on adjuvant induced rheumatoid like disease in male albino rats. Zagazig University Medical Journal 4: 667-691.
- 21. Swinscow T (1994) Statistics at square articles published in the Br Med J (9th estdn) Latimer Trend and Company.
- Vorobioff J, Bredfeldt JE, Groszmann RJ (1983) Hyperdynamic circulation in portal-hypertensive rat model: a primary factor for maintenance of chronic portal hypertension. Am J Physiol 244: G52-57.
- 23. Abraldes JG, Iwakiri Y, Loureiro-Silva M, Haq O, Sessa WC, et al. (2006) Mild increases in portal pressure upregulate vascular endothelial growth factor and endothelial nitric oxide synthase in the intestinal microcirculatory bed, leading to a hyperdynamic state. Am J Physiol-Gastrointest Liver Physiol 290: 980-987.
- 24. Sánchez-Patán F, Anchuelo R, Aller MA, Vara E, García C, et al. (2008) Chronic prehepatic portal hypertension in the rat: is it a type of Metabolic Inflammatory Syndrome? Lipids Health and Dis 7:383-394.
- Palma MD, Aller MA, Vara E, Nava MP, Garcia C, et al. (2005) Portal hypertension produces an evolutive hepato-intestinal pro- and anti-inflammatory response in the rat. Cytokine 31: 213-226.
- Martell M, Coll M, Ezkurdia N, Raurell I, Genescà J (2010) Physiopathology of splanchnic vasodilation in portal hypertension. World J Hepatol 2: 208-220.
- Xu J, Cao H, Liu H, Wu ZY (2008) Role of nitric oxide synthase and cyclooxygenase in hyper dynamic splanchnic circulation of portal hypertension. Hepatobiliary Pancreat Dis Int 7: 503-508.
- Imani Fooladi AA, Mahmoodzadeh Hosseini H, Nourani MR, Khani S, Alavian SM (2013) Probiotic as a novel treatment strategy against liver disease. Hepat Mon 13: e7521.

 Vorobioff J, Picabea E, Gamen M, Villavicencio R, Bordato J, et al. (1993) Propranolol compared with propranolol plus isosorbide di nitrate in portalhypertensive patients: long-term hemodynamic and renal effects. Journal of Hepatology 18: 477-484.

Page 6 of 4

- Parez-Paramo M, Muaoz J, Albillos A, Freile I, Portero F, et al. (2000) Effect of propranolol on the factors promoting bacterial translocation in cirrhotic rats with ascites. Hepatology 31: 43-48.
- Hsieh MC, Kuo JM, Lai CS, Wu H, Sang S (2008) (6)-Shogaol induces apoptosis in human colorectal carcinoma cells via ROS production, caspase activation, and GADD 153 expression. Mol Nutr Food Res 52:527–537.
- Nicoll R, Henein MY (2009) Ginger (*Zingiber officinale* Roscoe): a hot remedy for cardiovascular disease? Int J Cardiol 131: 408-409.
- Rhode J, Fogoros S, Zick S, Wahl H, Griffith KA, et al. (2007) Ginger inhibits cell growth and modulates angiogenic factors in ovarian cancer cells. BMC Complement Altern Med 7: 44.
- Wakabayashi T (2002) Mega mitochondria formation physiology and pathology. J Cell Mol Med 6: 497-538.
- Prieto I, Jimanez F, Aller MA, Nava MP, Vara E, et al. (2005) Tumor necrosis factor-alpha, interleukin-1beta and nitric oxide: induction of liver megamitochondria in prehepatic portal hypertensive rats. World J Surg 29: 903-908.
- 36. Sigala B, McKee C, Soeda J, Pazienza V, Morgan M (2013) Sympathetic nervous system catecholamine and neuropeptide Y neurotransmitters are upregulated in human NAFLD and modulate the fibrogenic function of hepatic stellate cells. PLoS One 8:e72928.
- 37. Habib SH, Makpol S, Abdul Hamid NA, Das S, Ngah WZ, et al. (2008) Ginger extract (*Zingiber officinale*) has anti-cancer and anti-inflammatory effects on ethionine-induced hepatoma rats. Clinics (Sao Paulo) 63: 807-813.
- Blikslager AT, Moeser AJ, Gookin JL, Jones SL, Odle J (2007) Restoration of barrier function in injured intestinal mucosa. Physiol Rev 87: 545-564.
- 39. Aller MA, Arias JL, Cruz A, Arias J (2007) Inflammation: a way to understanding the evolution of portal hypertension. Theor Biol Med Model 4: 44.
- Rafailidis S, Demertzidis C, Ballas K, Alatsakis M, Symeonidis N, et al. (2009) Effect of early propranolol administration on portal hypertensive gastropathy in cirrhotic rats. World J Gastroenterol 15: 4284-4289.
- 41. Fizanne L, RÃgenet N, Wang J, Oberti F, Moal F, et al. (2008) Hemodynamic effects of the early and long-term administration of propranolol in rats with intrahepatic portal hypertension. Hepatol Int 2: 457-464.