

Research Open Access

# Cutaneous Adverse Reactions during Anti-Tnf Alpha Treatment for Inflammatory Bowel Diseases: The Experience of the Dermatology Clinic of Cagliari (Italy)

Atzori L1\*, Mantovani L1, Pinna AL2, Pau M2 and Usai P3

<sup>1</sup>Dermatology Clinic, Department Medical Science M.Aresu, University of Cagliari, Italy

<sup>2</sup>SC of Dermatology, AOU of Cagliari, Italy

\*Corresponding author: Atzori Laura, Clinica Dermatologica, Via Ospedale 54, 09124 Cagliari, Italy, Tel: 00390706092324; Fax: 00390706092580;

E- mail: atzoril@unica.it

Received date: July 13, 2015; Accepted date: July 29, 2015; Published date: August 05, 2015

Copyright: © 2015 Atzori L, et al. This is an open-access article distributed under the terms of the Creative Commons Attribution License, which permits unrestricted use, distribution, and reproduction in any medium, provided the original author and source are credited.

#### **Abstract**

## **Background**

Anti-tumour necrosis factor alpha are a well-documented class of disease-modifying therapy for inflammatory bowel diseases, including Crohn's disease and ulcerative colitis. The monoclonal anti-TNF $\alpha$  antibody Infliximab and Adalimumab are the current approved drugs in Italy, showing high efficacy, but also variable clinically significant adverse effects.

#### Method

From 2012, an observational prospective study was activated at the Dermatology Clinic of Cagliari University, to screen all patients with inflammatory bowel diseases treated with Infliximab and Adalimumab for cutaneous adverse reactions and skin cancers. A basal visit, complete of melanocytic lesions digital image recording was performed in all patients referred from the Gastroenterology Unit of the same University Hospital. Subsequent visits were performed when new lesions or modification of the skin appearance occurred. All cutaneous adverse reactions associated with anti-TNF treatment were reported to the Italian Pharmacovigilance network.

# Results

Ninety-one patients were included in the study: 58 (31 women and 27 men) patients affected by Crohn's disease, (the age range was between 16 and 69 years), and 33 patients with ulcerative colitis (15 women and 17 men; age range between 21 and 68 years). Proportion of patients treated with infliximab (52%) was similar to adalimumab (48%). Cutaneous adverse reactions were observed in 38 patients (42%): 20 were taking Infliximab (52%) and 18 Adalimumab (48%). Adverse reactions observed by frequency included: infections (32%), eczematous dermatitis (23%), infusion systemic reactions and at the injection site (5.7%), psoriasis paradoxical reaction (5.7%), followed by a mixture of different cutaneous reactions, including urticaria, photosensitivity, chronic lupus erythematosus, lichenoid eruption, alopecia areata, hypertrichosis. Benign skin tumors eruption (15%) and basal cell carcinoma (2.8%) occurrence were also noted. Patient with dysplastic melanocytic nevi (10%) at screening were regularly followed with digital dermoscopy, but no one showed changes in the study period.

# Conclusion

Our sample of patients had a high rate of skin adverse reactions (42%), but considering severity, no case required definitive discontinuation of therapy. Dermatologist support might be critical to optimize biological agent management in inflammatory bowel diseases, performing a careful basal screening, strict monitoring of adverse reactions and prompt intervention, as well as educating the patient towards skin cancer prevention, considering the long-term drug exposure.

**Keywords:** Pharmacovigilance; Drug safety; Anti-tumour necrosis factor alpha; Anti-  $TNF\alpha$ ; infliximab; Adalimumab; Cutaneous adverse reactions

## Introduction

Tumour necrosis factor alpha (TNFα) is a pro-inflammatory cytokine that plays a number of immunoregulatory and systemic effects, representing a key target for therapeutic intervention [1].

<sup>&</sup>lt;sup>3</sup>Gastroenterology Unit, Department Medical Science M.Aresu, University of Cagliari, Italy

Citation: Atzori L, Mantovani L, Pinna AL, Pau M, Usai P (2015) Cutaneous Adverse Reactions during Anti-Tnf Alpha Treatment for Inflammatory Bowel Diseases: The Experience of the Dermatology Clinic of Cagliari (Italy). J Pharmacovigilance S2: 004. doi: 10.4172/2329-6887.S2-004

Page 2 of 9

Although expressed predominantly by macrophages, it is also produced by other cells, such as lymphocytes, monocytes, keratinocytes, fibroblasts, and its receptors are expressed on almost all cells [2,3]. An overproduction of TNFa might affect inflammatory bowel diseases, such as Crohn's disease and ulcerative colitis [3-6].

Impressive efficacy, with near-remission achievement and longterm functional improvement, has suggested the chance of altering the natural history of these diseases [7-9]. Overall, anti-TNFα biological agent therapy is well tolerated, but not devoid of side effects: infections, malignancies, demyelinating diseases, aplastic anemia, congestive heart failure and induction of autoimmune diseases [8-12].

Several recent studies and observations have shown that about 25% of patients treated with anti-TNFα biological agent develop cutaneous adverse reactions [13-15]. A wide range of skin manifestations has been described: infusion systemic reactions and at the injection site [16,17], infectious complications [18], eczematous dermatitis [13,19], psoriasis [20,21], and non-melanoma skin cancer [22,23].

More rarely, lupus erythematosus [24,25], acneiform eruption [26], sarcoidosis [27], anular granuloma [28], interstitial granulomatous dermatitis [29], lichenoid eruptions [30], erythema multiforme [31], leucocytoclasic vasculitis [32], purpura [33], dermatomyositis [34], eruptive benign lesions [35], and melanoma [36-38] are reported. In the present paper, we have focused on cutaneous adverse reactions to anti-TNF $\alpha$  agents and their proper management, comparing our data and results with those reported in the international literature.

## Materials and Methods

An observational study taking into account the cutaneous adverse reactions associated with anti-TNFa treatment for Crohn's disease or ulcerative colitis was conducted at the Dermatologic Clinic of Cagliari State University, from July 2012 to June 2015. The prospective design of the study recruited all consecutive patients attending the Gastroenterology Unit of the Surgical Department of the same University, hospitalized or outpatients, at the moment of screening before starting treatment (naïve patients), but also currently treated patients, during follow-up visits. Careful attention was paid not to duplicate cases.

Informed agreement was asked to the patients, although no additional ethical committee authorization was required, being the pharmacovigilance activities part of good clinical practice. A basal visit, complete of melanocytic lesions digital dermoscope image recording was performed in all patients (FotoFinder Systems GmbH; Deutschland), subsequent visits were performed when new lesions or modification of the skin appearance occurred. Clinical cutaneous findings were recorded on electronic worksheet in Excel format, including personal information, past and present medical history, with particular regard to skin cancers, type of regimen and treatment duration. Additional information for melanoma risk factors were investigated.

Among anti-TNFα, only Infliximab and Adalimumab are currently registered for chronic inflammatory bowel diseases (IBD) in Italy [39]. All documented cutaneous adverse reactions were electronically reported to the Italian Pharmacovigilance Agency. The diagnostic criteria for adverse cutaneous reaction followed the World Health Organization (WHO) Collaborating Centre for Drug Monitoring recommendations and the criteria for journal reporting, including clinical features, circumstantial evidence, time relationships between taking the drug and rash onset, and exclusion of alternative diagnoses [40]. For this purpose, accurate allergic and pharmacologic anamnesis, as well as a history of previous reactions to drugs was obtained from the patients and general practitioners.

A MEDLINE search of the reviews on cutaneous adverse events associated with anti-TNF treatment reported until 2015 was performed to compare our data with literature esteem. The search term used were Infliximab, Adalimumab, Crohn disease, ulcerative colitis, cutaneous adverse events, anti-TNFα drug reactions, skin cancer, melanoma.

# Results

In a 3-year period, 91 (46 women (51%) and 45 men) patients with inflammatory bowel disease were referred to the Dermatology Clinic of the Cagliari State University for skin screening (Table 1). Fifty-eight patients (31 women and 27 men) had Crohn's disease (64%): the age range was between 16 and 69 years.

Inflammatory Bowel Diseases		Males	Females	Age range	Treatment	Infliximab	Adalimumab
					duration		
Crohn's Disease	58 (64%)	27	31	16-69 years	2006-2015	21	37
Ulcerative colitis	33 (36%)	18	15	21-68 years	2008-2015	27	6
Total	91	45 (49%)	46 (51%)	16-69 years	2006-2015	48 (52%)	43 (48%)

**Table 1:** Anti-TNF alpha cutaneous adverse reactions: Patients' demographics from 2013 to 2015.

Thirty-three patients (15 women and 18 men) had ulcerative colitis (36%): the age range was between 21 and 68 years (Table 1). Proportion of patients treated with infliximab (52%) was comparable to those taking adalimumab (48%), considering that majority of ulcerative colitis patients have usually severe diseases, better responding to infliximab, while Cronh's patients are usually well managed with domiciliary subcutaneous injection of adalimumab.

During the study period, 4 patients had to shift from adalimumab to infliximab due to partial disease control or worsening; while by converse good clinical response allowed 2 patients to pass from infliximab to adalimumab.

Among melanoma risk factors investigation, a family history of melanoma (Table 2) was reported in only one patient (1.1%), none had a personal history of melanoma, one patient had more than 50 nevi Atzori L, Mantovani L, Pinna AL, Pau M, Usai P (2015) Cutaneous Adverse Reactions during Anti-Tnf Alpha Treatment for Inflammatory Bowel Diseases: The Experience of the Dermatology Clinic of Cagliari (Italy). J Pharmacovigilance S2: 004. doi: 10.4172/2329-6887.S2-004

Page 3 of 9

(1.1 %), two patients referred repeated sunburns in childhood (2.2%), and three patients showed a Fitzpatrick skin type I-II (3.4%), while the

presence of clinically atypical nevi was detected in 9 patients (10.1%) (Table 2).

Risk factors	N° cases (%)
Family history of melanoma	1 (1.1%)
Personal history of melanoma	0
More than 50 nevi	1 (1.1%)
Presence of dysplastic nevi	9 (10.1%)
History of childhood sun-burns	2 (2.2%)
Fitzpatrick Skin type I-II	3 (3.4%)
Use of tanning bed	0
Chronic immunosuppression	89 (100%)

**Table 2:** Anti-TNF alpha cutaneous adverse reactions: melanoma risk factors investigation.

All patients should be considered at risk for skin cancer due to the chronic immunosuppression (100%). The nine patients with clinical and dermoscopy dysplastic nevi underwent a 6 and 12-month videodermoscope follow-up, and none required surgical treatment. A reassessment was recommended to all patients at the appearance of any new skin lesions or changes of the pre-existing condition.

Cutaneous adverse reactions were documented in 38 patients (42%) (Table 3), 20 patients (52.6%) taking Infliximab and the remaining 18

Adalimumab (47.4%). Frequency in respect to disease was similar: 43% of Crohn's patients experienced a kind of skin reaction, and 42% of the Ulcerative colitis affected patients.

Considering the rate of reaction for each disease in respect to the number of patients treated with the same drug, no differences were detected, neither peculiar differences related to the sex (52% females/48% males).

Inflammatory Bowel Diseases		Total patients with ADR (%)	Infliximab	Adalimumab	
			ADRs/total exposed	ADRs/total exposed	
Crohn's Disease	58 cases	24 (43%)	9/21 (43%)	15/37 (40%)	
		15 females	4 females	11 females	
		9 males	5 males	4 males	
Ulcerative colitis	33 cases	14 (42%)	11/27 (41%)	3/6 (50%)	
		5 females	5 females	0 females	
		9 males	6 males	3 males	
Total	91 cases	38 (42%)	20/48 (42%)	18/43 (42%)	
		20 females (52%)	9 females (45%)	11 females (61%)	
		18 males (48%)	11 males (55%)	7 males (39%)	

Table 3: Anti-TNF alpha cutaneous adverse reactions: frequency in respect to the disease and type of drug administration.

The total number of cutaneous adverse reactions seen (69) was greater than the number of affected patients (Table 4), as several patients experienced more than one adverse event during the study period.

Clinical adverse events observed by frequency were (Table 5): infections (32%), eczematous dermatitis (23%), infusion systemic reactions and at the injection site, paradoxal psoriasis onset or worsening (5.7%), followed by a mixture of different cutaneous reactions, including urticarial reactions, chronic lupus erythematosus, lichenoid eruption, erythema nodosum, alopecia areata.

All eczematous dermatitis were moderately itching, causing valuable discomfort to the patients. Benign skin tumors were included in the study when occurring and increasing rapidly in numbers (eruptive) after treatment initiation (15%).

Only two cases of basal cell carcinoma were diagnosed (2.8%), respectively in a 50 and 40 year-old Caucasian man, after 26 and 38 months of adalimumab administration (data not shown on tables).

Citation: Atzori L, Mantovani L, Pinna AL, Pau M, Usai P (2015) Cutaneous Adverse Reactions during Anti-Tnf Alpha Treatment for Inflammatory Bowel Diseases: The Experience of the Dermatology Clinic of Cagliari (Italy). J Pharmacovigilance S2: 004. doi:

Intection	Reaction categories	Etiology/Clinical form	N° cases	Infliximab	Adalimumab
Saze   Publication   Publica	Infection	Viral	13	7	3
Molluscum contagiosum	22/69 ADRs	Herpes simplex	10	0	2
Bacterial   Foliculitis (medium deep)   3	(32%)		2	1	0
Foliculitis (medium deep)   Deep folicular infection (tooli)   Demator infection (tooli)   Demator (		Molluscum contagiosum	1		
Deep folicular infection (boil)   1   1   1   1   1   1   1   1   1		Bacterial	5	2	1
Whitlow		Folliculitis (medium deep)	3	1	0
Mycosis			1	0	1
Candida infection (intertrigo)   Dermatophyte (tinea manum)   1		• Whitlow	1		
Dermatophyte (tinea manum)		Mycosis	3	1	1
Parasites   Cutaneous leishmaniosis (hand)		Candida infection (intertrigo)	2	1	0
Cutaneous leishmaniosis (hand)		Dermatophyte (tinea manum)	1		
Eczematous dermatitis		Parasites	1	1	0
Severe xerosis (ictyosiform; pytrinaisis rosea like)		Cutaneous leishmaniosis (hand)			
Periflexural and neck (atopic dematitis like)	Eczematous dermatitis		11	6	5
Hand contact dermatitis	16/69 ADRs		2	1	1
Infusion/Injection	(23%)		2	0	2
4/69 (5.7%)       Infusion reaction       1       1       1       0         Psoriasis       Patients with previous history of psoriasis       3       2       1         4/69 (5.7%)       - Pustular palmo-plantar psoriasis       2       1       1         (5.7%)       - Psoriasis invertita       1       1       0         (5.7%)       - Psoriasis invertita       1       0       1         De novo diagnosis       1       0       1         Miscellanea of Autoimmune       - Urticaria/symptomatic dermographism       3       1       2         Auto-inflammatory dermatitis 10/69       - Chronic Lupus Erythematosus       2       0       2         - Chronic Lupus Erythematosus       1       0       1         - Lichenoid eruption       1       0       1         - Erythema nodosum       1       0       1         - Areate alopecia       1       1       0         - Hypertrichosis       4       1       3         (onset/increasing after drug initiation)       Eruptive ruby angiomas       4       1       3         11/69       Eruptive ruby angiomas       3       2       0       2         11/69       Eruptive ruby an		Trand contact dermatitis	1	1	0
Psoriasis	Infusion/injection	Injections site reactions	3	0	3
Patients with previous history of psoriasis   3	4/69	Infusion reaction	1	1	0
A/69	(5.7%)				
Psoriasis invertita	Psoriasis	Patients with previous history of psoriasis	3	2	1
De novo diagnosis	4/69	Pustular palmo-plantar psoriasis	2	1	1
Miscellanea of Autoimmune Auto-inflammatory dermatitis 10/69 (14.4%)  Lichenoid eruption Erythema nodosum Areate alopecia Hypertrichosis  Benign skin tumors (onset/increasing after drug initiation) 11/69 (15%)  Skin cancer 2/69 (2.8%)	(5.7%)	Psoriasis invertita	1	1	0
Auto-inflammatory dermatitis 10/69 (14.4%) (14.4%) (14.4%) (14.4%) (15.4%)  Benign skin tumors (onset/increasing after drug initiation) 11/69 (15%)  Skin cancer 2 0 2 0 1 1 0 1 1 0 1 1 0 1 1 0 0 1 0 0 1 1 1 0 0 1 0 0 0 1 0 0 1 0 0 0 1 0 0 0 1 0 0 0 1 0 0 0 1 0 0 0 1 0 0 0 1 0		De novo diagnosis	1	0	1
10/69	Miscellanea of Autoimmune		3	1	2
10/69	Auto-inflammatory dermatitis		2	0	2
1	10/69		1	0	1
Areate alopecia	(14.4%)	The state of the s	1	0	1
Benign skin tumors   Seborrheic keratosis   4			1	1	0
Benign skin tumors (onset/increasing after drug initiation) 11/69 (15%)  Skin cancer 2/69 (2.8%)		Hypertrichosis	1	0	1
(onset/increasing after drug initiation) 11/69 (15%)  Skin cancer 2/69 (2.8%)  Eruptive ruby angiomas Fibropapillomas  4 1 3 2 1 1 3 5 1 4 1 0 3 7 7 7 8 8 9 9 9 9 9 9 9 9 9 9 9 9 9 9 9			1	1	0
initiation)         11/69           (15%)         Fibropapillomas           Skin cancer         Basal cell carcinoma           2/69           (2.8%)	Benign skin tumors	Seborrheic keratosis	4	1	3
11/69 (15%)  Skin cancer 2/69 (2.8%)	(onset/increasing after drug	Eruptive ruby angiomas	4	1	3
(15%)         Skin cancer         2         0         2           2/69 (2.8%)         (2.8%)         0         2	·	Fibropapillomas	3	2	1
Skin cancer         Basal cell carcinoma         2         0         2           2/69 (2.8%)         0         2         0         0					
2/69 (2.8%)		Basal cell carcinoma	2	0	2
(2.8%)			-	_	_
	· '	Total cutaneous ADRs	69	31 (45%)	38 (55%)

**Table 4:** anti-TNF alpha cutaneous adverse reactions: clinical manifestations ordered by frequency of observation. Several patients underwent more than one episode and/or different type of reactions during the study period.

The reactions observed were mainly mild to moderate in severity (Table 5), treated with symptomatic general and local options. Temporary discontinuation of anti-TNF alpha therapy was performed in more severe conditions (10%), but in no case definitive discontinuation of therapy was required.

Atzori L, Mantovani L, Pinna AL, Pau M, Usai P (2015) Cutaneous Adverse Reactions during Anti-Tnf Alpha Treatment for Inflammatory Bowel Diseases: The Experience of the Dermatology Clinic of Cagliari (Italy). J Pharmacovigilance S2: 004. doi: 10.4172/2329-6887.S2-004

Page 5 of 9

Skin manifestation	Treatment without drug withdrawal	Temporary drug withdrawal	Definitive withdrawal
Viral infection	10	3	0
Bacterial infection	4	1	0
Mycosis	3	0	0
Cutaneous leishmaniasis	0	1	0
Eczematous dermatitis	16	0	0
Injections site reactions	3	0	0
Infusion reaction	1	1	0
Psoriasis	4	1	0
Urticaria/symptomatic dermographism	3	0	0
Photo sensibility	2	0	0
Chronic Lupus Erythematosus	1	0	0
Lichenoid eruption	1	0	0
Erythema nodosum	1	0	0
Areate alopecia	1	0	0
Hypertrichosis	1	0	0
Benign skin tumors	11	0	0
Basal cell carcinoma	2	0	0
TOTAL cutaneous ADRs	69	7 (10%)	0 (100%)

Table 5: anti-TNF alpha cutaneous adverse reactions: frequency of cases requiring temporary or definitive drug dismission.

# Discussion

Cutaneous adverse reactions associated with anti-TNFa therapy are subject of several reviews and meta-analysis, considering randomized controlled trials, and open label studies [12-15]. Besides, observational studies are more representative of daily clinical practice. Our survey recruited patients reporting even very mild skin modifications, which do not require treatment modification, but slightly affect the quality of life, and which might have worsen if not promptly recognized and treated. Dermatologist's consultation is important to suggest preventive measures, collect precise anamnestic information and recognize minimal skin findings, especially before the biologic treatment is administered to avoid eventual over-esteem of drug responsibility. Minimal skin disorders observed at the screening visits were excluded from the study, representing specific and non-specific findings related to the chronic immune activation and saline/ nutritional depletion of active inflammatory bowel diseases, as well as other immunosuppressive therapy side effects [41-44]. In our biologic "naïve" patients, history of herpes infections, steroidal acne and diffuse folliculitis, striae distensae, skin fragility with capillarity, and one case of leucocytoclasic vasculits were recorded and excluded from the study if further presenting under biologic treatment in that patient. Thus, association specificity to drug exposure of the present case collection should be considered reliable. Each type of reaction observed in our

experience is discussed thoroughly below, compared with literature reported evidence.

## **Infectious complications**

Skin infections were the most frequent adverse event observed (32%), as well as reported in current literature findings [13-15,18]. Viral etiology is by far the most common observation, although bacterial infections were clinically more severe, as well as the occurrence of a dermatophyte infection and a cutaneous leishmaniasis might be worth of note in the present survey (Figure 1). A slight increased association with the administration of Infliximab was noted (14/8 cases; 63%), further in agreement with literature, reporting an increased risk of 2.51 times compared to naive subjects [18]. In contrast with literature, reporting several life-threatening infections associated with anti-TNF alpha therapy [10,32,45-47], our patients experienced mild to moderate diseases, mostly self-resolving and/or successfully treated with specific systemic and topical therapy (90%). A peculiar exception is the cutaneous leishmaniasis, occurring on the left hand of a Crohn's patient under Infliximab, in which the drug was withdrawn for two months, to consent meglumine antimoniate (Glucantim) intralesional administration (1 ml weekly for 5 weeks), following our previous experiences in similar infections [48]. After infection recovery, the biologic treatment was re-introduced, but the decision to shift to Adalimumab was judged more prudential by the gastro-enterologist.

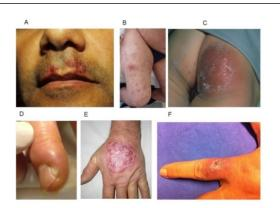

Figure 1: Example of some infections associated with anti-TNF alpha treatment: recurrent herpes infection (inset A), diffuse leg folliculitis (inset B), a gluteal boil (inset C), a whitlow case (inset D), a dermatophyte infection of the hand, misdiagnosed and treated with corticosteroid cream (inset E), the cutaneous leishmaniasis case.

A possible explanation of the absence of severe events, in our sample, is the prospective nature of the survey, with strict patient vigilance, and prompt recognition and infection treatment. Moreover, patients were mostly young adults, without significant comorbidity. There is ample evidence that factors such as advanced age, concomitant disease and a long-lasting disease greatly increase the risk of developing a sepsis, whereas the young age and early detection of the underlying disease are protective factors [45].

#### **Eczematous dermatitis**

Moderate to severe xerosis, with some exudative patches and itching lesions (Figure 2) appeared in 16 patients (23%), second in frequency only to infections, corresponding to literature datum of a 18% incidence rate [16]. No differences were noted in respect to the administered drug. In agreement with the literature the events are generally mild to moderate [15], not requiring biologic treatment modification, and responding to daily moisturizing with emollients and keratolytic agents in the majority of patients. Beside, all patients complained for itching, sometimes impairing night sleeping, and ameliorated by short curses of systemic antihistamine therapy. The most severe cases were also supported with local medium potency corticosteroids. A personal and /or familiar history of atopy has been suggested as the only factor predictive of eczematous complications during anti-TNF treatment [15], due to a certain Th1/Th2 imbalance, with a prevalence of Th2 activity, worsening clinical conditions just as atopic dermatitis [49]. The eczematous findings appear generally after the first month of therapy. None of our case reported previous atopic dermatits or a family history of atopy.

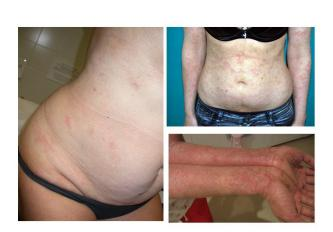

Figure 2: Some examples of the most severe eczematous dermatitis during anti-TNF alpha therapy.

# **Injection/infusion reactions**

Although these reaction are very frequently reported in clinical trials, with an incidence rate of 13.4% [18], requiring drug discontinuation in 1% of cases; our experience was reassuring (5.7%), with only one infusion reaction, although quite severe, and 3 injection site reactions (Figure 3). They are considered a direct manifestation of the drug immunogenicity [8,14], generally more frequent during infusion therapy with Infliximab [17]. Conversely, in our sample the reactions involved more patients receiving Adalimumab. Temporary withdrawn of the treatment was needed in the infusion reaction, but subsequent re-exposure after antihistamine and steroids premedication was well tolerated. One possible explanation of the increased tolerability of both treatments in our experience could result from the improved use of administration protocols, such as delivery of premedication therapy, heedful control of the infusion rate, and the careful monitoring of vital clinical parameters. Appropriate education of patients about the correct use of the device to subcutaneous Adalimumab injections is also crucial. All patients in our experience received first 2-4 injections under nursing surveillance, only when absolutely confident with the device being allowed to make it at home. In patients with allergic diathesis it had also been planned prophylactic therapy with corticosteroids and antihistamines two days before and the infusion day.

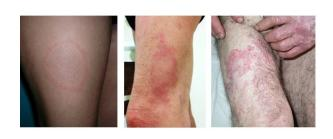

Figure 3: The three injection site reactions occurred in adalimumab treated patients.

Citation: Atzori L, Mantovani L, Pinna AL, Pau M, Usai P (2015) Cutaneous Adverse Reactions during Anti-Tnf Alpha Treatment for Inflammatory Bowel Diseases: The Experience of the Dermatology Clinic of Cagliari (Italy). J Pharmacovigilance S2: 004. doi: 10.4172/2329-6887.S2-004

Page 7 of 9

#### **Psoriasis**

A paradox effect of anti-TNF inducing psoriasis onset is significantly reported in the literature, with rates between 12%-18% [19-21,50] in patients treated with Adalimumab and 6.6% in those taking Infliximab [50]. Incidence of such events in our sample was quite lower, without differences among drugs, all patients affected with Crohn's disease. Three of them had a pre-existing diagnosis of psoriasis vulgaris, that changed to pustular palmoplantar lesions in 2, and inverse psoriasis in the other patient after the biologic agents introduction (Figure 4).

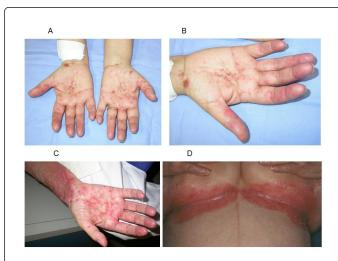

Figure 4: The two pustular palmar psoriasiform eruptions, and the inverted psoriasis case occurred in patients treated with anti-TNF alpha for inflammatory bowel diseases.

Only one patient developed a newly diagnosed psoriasis, with pustular lesions on palms and soles, but also a diffuse suberythrodermal psoriasis. The majority of literature reported patients present a negative personal medical history for psoriasis [51]. Both in our sample and in the literature lesions are pustular, the events usually occurring at the third or fourth administration [3,50]. Topical therapy was based on specific two-compound combination (Calcipotriol and Betamethasone gel). In the most severe reaction, adalimumab was discontinuated and the decision to switch to Infliximab better controlled the disease, with complete remission after 2 months. The pathophysiologic mechanism underlying this paradoxical effect has not yet been clarified: a claimed hypothesis is that the cytokines imbalance might lead to excessive dendritic cells production of IFN, in genetically predisposed individuals [19]. It is also possible that genetic polymorphisms play a role in blocking TNFα: future genomic study of patients with such events could clarify the mechanisms triggering these reactions [51].

# Miscellaneous skin reactions

Several inflammatory conditions are reported in anecdotal association to anti-TNF treatment, such as the lupus erythematosus, lichenoid dermatitis, urticarial reactions we also observed [13,24-30,52]. Peculiar findings were the occurrence of a symptomatic photosensitivity, requiring active photo protection in two subject with IV to V Fitzpatrick phototype; an alopecia areata, and a hypertrichosis case, which are rarely reported controversial events [53-57].

In addition to the above clinical manifestations, the literature reports a wide range of events, which may be included among these miscellaneous adverse reactions, and that we have not been able to appreciate given the limited sample of patients.

# Eruptive benign lesions

In our series, the eruptive growth of benign lesions was also recorded (15%), mainly seborrheic keratosis and ruby angiomas, followed by neck and groins fibropapillomas. These events are considered rare, closely associated to adalimumab [35]. Underestimation is plausible, pharmacovigilance focusing on more severe and debilitating adverse reactions, but the eruptive appearance is usually considered a clue to immunosuppression, and it is also an alarming events for patients, educated to advise the physician of any new skin proliferating lesion. Being totally benign tumors, further investigation was not needed and physical therapy indicated only for aesthetic purposes.

#### Skin cancers

Large scale studies reported a non-melanoma skin cancer (NMSC) incidence rate of 3%, a low degree of association, without significant differences according to the employed biological agent [22,23]. Thus, the occurrence of two basal cell carcinomas (2.8%) is an expected event. Lesions (Figure 5) were small in size and surgical excision performed without complications.

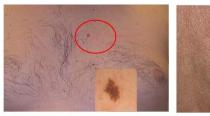

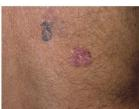

Figure 5: Two basal cells carcinoma case, respectively occurred on the chest of 40-year old Caucasian men, with peculiar dermoscopy findings, suggestive of a malignant melanocytic lesion, and a more typical basal cell carcinoma on the back of a 50-year old man, also carrying several seborrheic keratosis.

# Other malignancies

None of our patient developed systemic malignancies, particularly hematologic and/or solid tumors: a review of the literature does not provide a unanimous consensus. Several Authors deny the existence of a risk related to treatment with anti-TNFα [23], while other Authors reported a risk with an incidence rate of 1% [58]. A longer period of observation may provide more complete and statistically significant

Special consideration should be reserved to melanoma, as concern about the possible occurrence of primary lesions, as well as more aggressive course and activation of dormant lesions are controversial issues [22,23,37]. Two recent studies reported a significant degree of association, confirming the need for further studies in order to establish the actual existence of a risk [36,38]. Thus, a special attention was paid to the nevi control, with global photography and videodermatoscopy recording of all melanocytic lesions with notable Citation: Atzori L, Mantovani L, Pinna AL, Pau M, Usai P (2015) Cutaneous Adverse Reactions during Anti-Tnf Alpha Treatment for Inflammatory Bowel Diseases: The Experience of the Dermatology Clinic of Cagliari (Italy). J Pharmacovigilance S2: 004. doi: 10.4172/2329-6887.S2-004

Page 8 of 9

features. None of our patients required more invasive investigations, such as surgical excision and histological examination. Besides, melanoma occurrence seems to be correlated with the duration of anti-TNF administration, with a suggested meantime of 47.6 months from treatment beginning [43]. Long-term follow-up and patient education about skin pigmentary lesions changes are necessary to avoid any delay in diagnosis.

#### Conclusion

Overall, our sample of patients had a high rate of adverse reactions (42% of patients; 69 total events), but less severe than literature reports, in no case requiring definitive discontinuation of ant-TNF alpha therapy. Clinical findings were somewhat surprising, with less infusion reactions and paradoxical psoriasis compared to clinical trials experiences, and observation of much more rare events, such as photosensitivity, alopecia areata, hypertrichosis. Data are preliminary, and enrollment of more patients is warrant, as well as increasing longterm follow-up under treatment to detect more rare events, such as skin cancer and melanoma. The experience of the dermatologist can be invaluable in early recognition of adverse reactions and set proper treatment, which might avoid worsening, as well as interruption of biological administration.

#### References

- Eder P, Korybalska K, Linke K, Witowski J (2015) Angiogenesis-related proteins--their role in the pathogenesis and treatment of inflammatory bowel disease. Curr Protein Pept Sci 16: 249-258.
- Stokes DG, Kremer JM (2003) Potential of tumor necrosis factor neutralization strategies in rheumatologic disorders other than rheumatoid arthritis. Semin Arthritis Rheum 33: 1-18.
- Dahlén R, Strid H, Lundgren A, Isaksson S, Raghavan S, et al. (2013) Infliximab inhibits activation and effector functions of peripheral blood T cells in vitro from patients with clinically active ulcerative colitis. Scand J Immunol 78: 275-284.
- Oikonomopoulos A, van Deen WK, Hommes DW (2013) Anti-TNF antibodies in inflammatory bowel disease: do we finally know how it works? Curr Drug Targets 14: 1421-1432.
- Guo Y, Lu N, Bai A (2013) Clinical use and mechanisms of infliximab treatment on inflammatory bowel disease: a recent update. Biomed Res Int 2013: 581631.
- Peake ST, Bernardo D, Mann ER, Al-Hassi HO, Knight SC, et al. (2013) Mechanisms of action of anti-tumor necrosis factor  $\hat{I} \pm agents$  in Crohn's disease. Inflamm Bowel Dis 19: 1546-1555.
- Mandel MD, Miheller P, Müllner K, Golovics PA, Lakatos PL (2014) Have biologics changed the natural history of Crohn's disease? Dig Dis
- Zhou Z, Dai C, Liu WX (2015) Anti-TNF-A therapy about infliximab and adalimamab for the effectiveness in ulcerative colitis compared with conventional therapy: a meta-analysis. Hepatogastroenterology 62:
- Thorlund K, Druyts E2, Mills EJ3, Fedorak RN4, Marshall JK5 (2014) Adalimumab versus infliximab for the treatment of moderate to severe ulcerative colitis in adult patients naïve to anti-TNF therapy: an indirect treatment comparison meta-analysis. J Crohns Colitis 8: 571-581.
- Souto Rodriguez R, Swoger JM, Barreiro-De Acosta M, Regueiro M (2012) Maximizing the effect of biologics in inflammatory bowel disease. Minerva Gastroenterol Dietol 58: 101-122.
- 11. Song YN, Zheng P, Xiao JH, Lu ZJ (2014) Efficacy and safety of adalimumab for the Crohn's disease: a systematic review and metaanalysis of published randomized placebo-controlled trials. Eur J Clin Pharmacol 70: 907-914.

- Zhang D, Xiong B, Li X, Xu T, Yu M (2013) Meta-analysis: serious adverse events in Crohn's disease patients treated with TNF-alpha inhibitors. Hepatogastroenterology 60: 1333-1342.
- Pichler WJ1 (2006) Adverse side-effects to biological agents. Allergy 61:
- Nagy G, Lukács K, Sziray A, Fazekas K, Florián A, et al. (2011) [Adverse events during biological therapy -- focusing on dermatological sideeffects]. Orv Hetil 152: 212-220.
- 15. Flendrie M, Vissers WH, Creemers MC, de Jong EM, van de Kerkhof PC, et al. (2005) Dermatological conditions during TNF-alpha-blocking therapy in patients with rheumatoid arthritis: a prospective study. Arthritis Res Ther 7: R666-676.
- Murdaca G, Spanò F, Puppo F (2013) Selective TNF-α inhibitor-induced injection site reactions. Expert Opin Drug Saf 12: 187-193.
- Steenholdt C, Svenson M, Bendtzen K, Thomsen OØ, Brynskov J, et al. (2012) Acute and delayed hypersensitivity reactions to infliximab and adalimumab in a patient with Crohn's disease. J Crohns Colitis 6:
- Lee CW, Ali AI, Thompson AI, Forsythe RO, Marquez L, et al. (2009) The safety profile of anti-tumor necrosis factor therapy in inflammatory bowel disease in clinical practice: analysis of 620 patient-years follow-up. Aliment Pharmacol Ther 29: 286-297.
- Baumgart DC, Grittner U, Steingräber A, Azzaro M, Philipp S (2011) Frequency, phenotype, outcome, and therapeutic impact of skin reactions following initiation of adalimumab therapy: experience from a consecutive cohort of inflammatory bowel disease patients. Inflamm Bowel Dis 17: 2512-2520.
- Passarini B, Infusino SD, Barbieri E, Varotti E, Gionchetti P, et al. (2007) Cutaneous manifestations in inflammatory bowel diseases: eight cases of psoriasis induced by anti-tumor-necrosis-factor antibody therapy. Dermatology 215: 295-300.
- Richetta A, Mattozzi C, Carlomagno V, Maiani E, Carboni V, et al. (2008) A case of infliximab-induced psoriasis. Dermatol Online J 14: 9.
- Hernández MV, Sanmartí R, Cañete JD, Descalzo MA, Alsina M, et al. (2013) Cutaneous adverse events during treatment of chronic inflammatory rheumatic conditions with tumor necrosis factor antagonists: study using the Spanish registry of adverse events of biological therapies in rheumatic diseases. Arthritis Care Res (Hoboken) 65: 2024-2031.
- Askling J, Fahrbach K, Nordstrom B, Ross S, Schmid CH, et al. (2011) Cancer risk with tumor necrosis factor alpha (TNF) inhibitors: metaanalysis of randomized controlled trials of adalimumab, etanercept, and infliximab using patient level data. Pharmacoepidemiol Drug Saf 20:
- De Bandt M, Sibilia J, Le Loët X, Prouzeau S, Fautrel B, et al. (2005) Systemic lupus erythematosus induced by anti-tumour necrosis factor alpha therapy: a French national survey. Arthritis Res Ther 7: R545-551.
- West ES, Nanda K, Ofodile O, Rutledge J, Brandling-Bennett HA (2015) Adalimumab-Induced Cutaneous Lupus Erythematosus in a 16-Year-Old Girl with Juvenile Idiopathic Arthritis. Pediatr Dermatol 32: e140-144.
- Sun G, Wasko CA, Hsu S (2008) Acneiform eruption following anti-TNF-alpha treatment: a report of three cases. J Drugs Dermatol 7: 69-71.
- Dhaille F, Viseux V, Caudron A, Dadban A, Tribout C, et al. (2010) Cutaneous sarcoidosis occurring during anti-TNF-alpha treatment: report of two cases. Dermatology 220: 234-237.
- Voulgari PV, Markatseli TE, Exarchou SA, Zioga A, Drosos AA (2008) Granuloma anulare induced by anti-tumor necrosis factor therapy. Ann Rheum Dis 67: 567-570.
- Deng A, Harvey V, Sina B, Strobel D, Badros A, et al. (2006) Interstitial granulomatous dermatitis associated with the use of tumor necrosis factor alpha inhibitors. Arch Dermatol 142: 198-202.
- Vergara G, Silvestre JF, Betlloch I, Vela P, Albares MP, et al. (2002) Cutaneous drug eruption to infliximab: report of 4 cases with an interface dermatitis pattern. Arch Dermatol 138: 1258-1259.

Atzori L, Mantovani L, Pinna AL, Pau M, Usai P (2015) Cutaneous Adverse Reactions during Anti-Tnf Alpha Treatment for Inflammatory Bowel Diseases: The Experience of the Dermatology Clinic of Cagliari (Italy). J Pharmacovigilance S2: 004. doi: 10.4172/2329-6887.S2-004

Page 9 of 9

- 31. Beuthien W, Mellinghoff HU, von Kempis J (2004) Skin reaction to adalimumab. Arthritis Rheum 50: 1690-1692.
- McCain ME, Quinet RJ, Davis WE (2002) Etanercept and infliximab associated with cutaneous vasculitis. Rheumatology (Oxford) 41: 116-117.
- Wang LC, Medenica MM, Shea CR, Busbey S (2003) Infliximab-induced eczematid-like purpura of Doucas and Kapetenakis. J Am Acad Dermatol 49: 157-158.
- Klein R, Rosenbach M, Kim EJ, Kim B, Werth VP, et al. (2010) Tumor necrosis factor inhibitor-associated dermatomyositis. Arch Dermatol 146: 780-784.
- Eastman KL, Knezevich SR, Raugi GJ (2013) Eruptive seborrheic keratoses associated with adalimumab use. J Dermatol Case Rep 7: 60-63.
- Nardone B, Hammel JA, Raisch DW, Weaver LL, Schneider D, et al. (2014) Melanoma associated with tumour necrosis factor-Î ± inhibitors: a Research on Adverse Drug events And Reports (RADAR) project. Br J Dermatol 170: 1170-1172.
- Chabbert C, Adamski H, Guillet G, Sassolas B, Misery L, et al. (2014) Cutaneous melanoma in patients treated with tumour necrosis factor inhibitors: a retrospective series of 15 patients. J Eur Acad Dermatol Venereol 28: 1540-1544.
- Raaschou P, Simard JF, Holmqvist M, Askling J (2013) Rheumatoid arthtitis, anti-tumor necrosis factor therapy, and risk of malignant melanoma: nationwide population based prospective cohort study from Sweden. BMJ: 346: f1939.
- 39. Orlando A, Armuzzi A, Papi C, Annesre V, Ardizzone S et al. (2011) The Italian Society of Gastroenterology (SIGE) and the Italian Group for the study of Inflammatory Bowel Disease (IG-IBD) Clinical Practice Guidelines: The use of tumor necrosis factor-alpha antagonist therapy in Inflammatory Bowel Disease. Dig Liver Dis 43:1-20.
- Jones JK (1982) Criteria for journal reports of suspected drug reactions. Clin Pharm 1: 554-555.
- Károlyi Z, Erós N, Ujszászy L, Nagy G (2000) [Cutaneous and mucosal manifestations of inflammatory bowel diseases]. Orv Hetil 141: 1391-1395.
- Trash B, Patel M, Shah KR, Boland CR, Menter A (2013) Cutaneous manifestations of gastrointestinal disease: part II. J Am Acad Dermatol 68: 211.
- 43. Marzano AV, Borghi A, Stadnicki A, Crosti C, Cugno M (2014) Cutaneous manifestations in patients with inflammatory bowel diseases: pathophysiology, clinical features, and therapy. Inflamm Bowel Dis 20: 213-227.
- Martin D, Handler T, McDermott J (2011) Leucocytoclastic vasculitis in severe ulcerative colitis. Mil Med 176: 581-583.
- Goh L, Jewell T, Laversuch C, Samanta A (2013) A systematic review of the influence of anti-TNF on infection rates in patients with rheumatoid arthritis. Rev Bras Reumatol 53: 501-515.

- Singh JA, Cameron C2, Noorbaloochi S3, Cullis T4, Tucker M4, et al. (2015) Risk of serious infection in biological treatment of patients with rheumatoid arthritis: a systematic review and meta-analysis. Lancet 386: 258-265.
- 47. Kalb RE, Fiorentino DF2, Lebwohl MG3, Toole J4, Poulin Y5, et al. (2015) Risk of Serious Infection With Biologic and Systemic Treatment of Psoriasis: Results From the Psoriasis Longitudinal Assessment and Registry (PSOLAR). JAMA Dermatol.
- 48. Pau M, Atzori L, Aste N, Aste N (2009) Two cases of primary endonasal leishmaniasis in Sardinia (Italy). Dermatol Online J 15: 5.
- Chan JL, Davis-Reed L, Kimball AB (2004) Counter-regulatory balance: atopic dermatitis in patients undergoing infliximab infusion therapy. J Drugs Dermatol 3: 315-318.
- 50. Kip KE, Swoger JM, Grandinetti LM, Barrie AM 3rd, Greer JB, et al. (2013) Tumor necrosis factor Î ± antagonist-associated psoriasis in inflammatory diseases: an analysis of the FDA adverse event reporting system. Inflamm Bowel Dis 19: 1164-1172.
- Collamer AN, Battafarano DF (2010) Psoriatic skin lesions induced by tumor necrosis factor antagonist therapy: clinical features and possible immunopathogenesis. Semin Arthritis Rheum 40: 233-240.
- Wetter DA, Davis MD (2009) Lupus-like syndrome attributable to antitumor necrosis factor alpha therapy in 14 patients during an 8-year period at Mayo Clinic. Mayo Clin Proc 84: 979-984.
- 53. Tjioe M, Gerritsen MJ, Den Broeder AA, Van Hooijdonk CA, Kroot EJ, et al. (2003) Adalimumab, a fully human anti-TNF-alpha monoclonal antibody, treatment does not influence experimental UV response in the skin of rheumatoid arthritis patients. Exp Dermatol 12: 460-465.
- 54. Béné J, Moulis G, Auffret M, Lefevre G, Coquerelle P et al (2014) Alopecia induced by tumor necrosis-factor-alpha antagonist: description of 52 cases and disproportionality analysis in a nationwide pharmacovigilance database. Rheumatology 53: 1465-1469.
- Ribeiro LB, Rego JC, Estrada BD, Bastos PR, Piñeiro Maceira JM, et al. (2015) Alopecia secondary to anti-tumor necrosis factor-alpha therapy. An Bras Dermatol 90: 232-235.
- Schmutz JL (2015) [Alopecia areata occurring during anti-TNF-α therapy: A French prospective multicentre study]. Ann Dermatol Venereol 142: 386-387.
- Akarsu S, Tok F, Tekin L (2013) Concomitant alopecia areata and hypertrichosis after infliximab therapy: rara avis. Acta Reumatol Port 38: 49-50.
- Williams CJ, Peyrin-Biroulet L, Ford AC (2014) Systematic review with meta-analysis: malignancies with anti-tumour necrosis factor-α therapy in inflammatory bowel disease. Aliment Pharmacol Ther 39: 447-458.

This article was originally published in a special issue, entitled: "Medication Errors", Edited by Prashansa Agrwal, University of Arizona, USA